DTjournal

2020

Journal of Diagnostics and Treatment of Oral and Maxillofacial Pathology







Editors Oleksii Tymofieiev • Rui Fernandes (Kyiv, Ukraine • Jacksonville, FL, USA)



Official Journal of the Ukrainian Association for Maxillofacial and Oral Surgeons





№ R3M 804 252 B2



Сертифікат відповідності технічного регламенту щодо медичних виробів

Switzerland Aarbergerstrasse 107A, CH-2502 Biel, Phone/Fax +41 323230188 info@u-impl.com www.u-impl.com

Goals & Scope

Journal of Diagnostics & Treatment of Oral & Maxillofacial Pathology goals to publish the cutting-edge and peer-reviewed articles on work in oral and maxillofacial surgery and neighboring specialties. The journal includes the following topics: implants surgery, head and neck imaging, microvascular and reconstructive surgery, oral and maxillofacial pathology, head and neck surgery/oncology, TMJ lesions/disorders, head and neck trauma, plastic surgery, pharmacology/drugs. When citing this journal, abbreviate as J Diagn Treat Oral Maxillofac Pathol.

The Journal first registered in Ministry of Justice of Ukraine on July 28, 2016 Re-registration Certificate: KB №23999-13839ПР Issued on May 21, 2019 ISSN 2522-1965 (Online) ISSN 2519-2086 (Print)

4(1)2020

Frequency: 12 times a year

SUBSCRIPTION INDEX IN UKRAINE: 60077. Details at page A7

The Journal is included to the list of scientific professional publications (issued on December 28, 2017; protocol #1714) of Ministry of Education and Science of Ukraine. In that Journal the results of dissertation papers can be published for obtaining the degrees of Candidate and Doctor of Medical Sciences.

Citations

CrossRef, Google Scholar

Co-founders

Shupyk National Medical Academy of Postgraduate Education Private Higher Educational Establishment "Kyiv Medical University" OMF Publishing, LLC

Investments

Ellet E. (Ukraine)

Marketing and Advertising

Dushyna A.I. (Canada)

Ukrainian Association for Maxillofacial and Oral Surgeons (UAMOS)

4-A Profesora Pidvysotskogo Street, Kviv 01103, Ukraine.

Tel., fax: +38 (044) 528 35 17. E-mail: info.uamos@gmail.com UAMOS webpage: www.uamos.org



© 2020 Shupyk National Medical Academy of Postgraduate Education © 2020 Private Higher Educational Establishment "Kyiv Medical University"

© 2020 OMF PUBLISHING, LLC

Director, Journal Development Department

Kilipiris E. (Greece/Slovak Republic) varonos@live.co.uk Instagram: evangeloskilipiris

Members of Journal Development Department

Burtyn O.V. (Ukraine) Cruz R.L. (Brazil) Starodub Y. (New Zealand) Zaramello Costa B. (Brazil)

English Language Editors

Grishko T. (United Kingdom) Fesenko I.P., ScD, Leading Researcher (Ukraine)

> Ukrainian Language Editor Fesenko O.D. (Ukraine)

Lavout

Smirnova L.Ie. (Ukraine)

Scientific Adviser

Goushcha O., PhD (USA) Sirenko O.F., PhD, Assoc Prof (Ukraine)

Director, Legal Department

Popovych K.O. (Ukraine) kostiantyn.popovych@dtjournal.org

Associate Legal Advisers

Vashulenko O.V. (Ukraine) Vlasiuk T.O. (Ukraine)

Is Recommended by

Ukrainian Association for Maxillofacial and Oral Surgeons.

Published by

OMF Publishing, LLC 13-A Simferopolska Street, office 121, Kyiv, Ukraine, 02096 Tel: +38 (063) 293 18 13, Instagram: omf_publishing Printed in Ukraine

A majority of the articles published in the Journal of Diagnostics and Treatment of Oral and Maxillofacial Pathology are distributed under the terms of the Creative Commons Attribution 4.0 International License (http://creativecommons.org/licenses/by/4.0/), which permits unrestricted use, distribution, and reproduction in any medium, provided you give appropriate credit to the original author(s) and the source, provide a link to the Creative Commons license, and indicate if changes were made. The Creative Commons Public Domain Dedication waiver (http://creativecommons.org/publicdomain/zero/1.0/) applies to the data made available in this article, unless otherwise stated.

Editorial Board

JANUARY 2020 · VOLUME 4 · ISSUE 1 www.dtjournal.org

Editor in Chief

Tymofieiev O.O.

ScD, Prof, Honored Science and Technology Worker of Ukraine. The chair of both the Department for Maxillofacial Surgery at the Shupyk National Medical Academy of Postgraduate Education & the Department of Oral and Maxillofacial Surgery at the PHEE "Kyiv Medical University". President of Ukrainian Association for Maxillofacial & Oral Surgeons (uamos.org). Director General in the American Biographical Institute (USA). Deputy Director General in the International Biographical Centre (England).

Key textbooks: Diseases of the Salivary Glands [Ukrainian] (Tymofieiev. 1st ed, 2007), Manual of Maxillofacial & Oral Surgery [Russian] (Tymofieiev. 6th ed, 2019), Aesthetic, Plastic & Reconstructive Surgery of Maxillofacial Area & Neck [Georgian] (Tymofieiev. 1st ed, 2014), Anesthesia in Oral & Maxillofacial Surgery (Tymofieiev, Fesenko. 1st ed, 2016), Tumors of the Salivary Glands [Russian] (Tymofieiev, Beridze. 1st ed, 2017), Ameloblastomas of the Jaws: Features of the Clinical Course, Treatment & Prevention [Russian] (Tymofieiev, Ushko. 1st ed, 2018), Address: 4-a Prof Pidvysotskogo Street, Kyiv 01103, Ukraine. Tel., fax: +38 (044) 528 35 17 tymofieev@gmail.com; Instagram: oleksii.tymofieiev

Deputy Editors in Chief

Fernandes R.P.

MD, DMD, FACS, FRCS(Ed), Prof, Departments of Oral & Maxillofacial Surgery; Orthopedics, Neurosurgery, & General Surgery. Director, Head & Neck Oncology and Microvascular Surgery Fellowship. Chief, Division of Head & Neck Cancer. College of Medicine. University of Florida.

Regent – Region III (Southeast) of American College of Oral & Maxillofacial Surgeons (acoms.org).

Consulting Editor in 1) Oral and Maxillofacial Surgery Clinics of North America and 2) Atlas of the Oral and Maxillofacial Surgery Clinics of North America.

Key textbooks: Local & Regional Flaps in Head & Neck Reconstruction: A Practical Approach (Fernandes, 1st ed, 2014), Oral, Head & Neck Oncology & Reconstructive Surgery (Bell, Fernandes, Andersen, 1st ed, 2017)

(Jacksonville, Florida, USA) Instagram: rui_fernandes_

Savychuk N.O.

ScD, Prof, Honored Science and Technology Worker of Ukraine. Vice-Rector for Science at Shupyk National Medical Academy of Postgraduate Education (Kyiv, Ukraine)



FIGURE. Professor Oleksii O. Tymofieiev (*left*) and Professor Rui P. Fernandes (*right*) at 1st International Scientific Congress of the Azerbaijan Society of Oral and Maxillofacial Surgeons. 14 March, 2019; Baku, Azerbaijan.

Editorial Board

JANUARY 2020 · VOLUME 4 · ISSUE 1 www.dtjournal.org

Analytics of Journals & Publishers

Fesenko I.I., PhD, Assis Prof (Kyiv, Ukraine) Instagram: $dr_eugenfesenko$

Autoimmune Diseases

Naishtetik I.M., PhD (Kyiv, Ukraine) Instagram: irina_nayshtetik

Benign Clinical Conditions

Tymofieiev O.O., ScD, Prof (Ukraine)

Bone Augmentation Techniques

Casap N., Prof (Jerusalem, Israel)

Craniofacial Deformities

Richardson S., Visit Prof (Nagercoil, Tamil Nadu, India) Instagram: *drsunilrichardson*

Facial Feminization Surgery

Keojampa K.

(Los Angeles, California, USA) Instagram: keojampamd

Head & Neck Oncologic Surgery

Todd Hanna

(New York, New York, USA) Instagram: doctor.hanna

Web & Social Media Editor

Monteiro J.L.

(Recife, Pernambuco, Brazil) Instagram: joaoluizmonteiro

Review of Events

Khadem A.A. (Kyiv, Ukraine) Instagram: *aria_ni*

Section Editors

Head & Neck Radiology

Ahuja A.T., Prof (Hong Kong, SAR, China)

Microvascular Surgery

Fernandes R.P., Prof (Jacksonville, Florida, USA) Instagram: rui_fernandes_

Mohs Surgery

Khan M., Assis Prof (New York, New York, USA) Instagram: *khanmisbah6*

MRONI

Hatab N., PhD, Assis Prof (Ras Al Khaimah, UAE)

Myofascial Pain Disorders

Zhehulovych Z.Y., ScD, Prof (Kyiv, Ukraine)

Orthognathic Surgery

Brinhole M.

(São Paolo, São Paolo, Brazil) Instagram: dr_mario_brinhole

Osteosynthesis of Facial Bones

Kopchak A.V., ScD, Prof (Kyiv, Ukraine)

Pathology

Tuffaha M.S., ScD, Prof (Cottbus, Germany)

Managing Editor

Fesenko I.I., PhD, Assis Prof (Kyiv, Ukraine) i.i.fesenko@dtjournal.org Instagram: dr_eugenfesenko

Statistical Editor

Petasyuk G.A., ScD, Leading Researcher (Kyiv, Ukraine)

Images in Oral & Maxillofacial Surgery

Mosquera C., Clin Prof (Bogotá, D.C., Colombia) Instagram: *camilomaxilo*

Plastic Surgery

Fattahi T., Prof (Jacksonville, Florida, USA)

Robotic Surgery

Salman S.O., Assis Prof (Jacksonville, Florida, USA) Instagram: *sosalman*

Salivary Glands Diseases

Lisova I.G., ScD, Prof (Kharkiv, Ukraine)

TMJ Lesions Disorders

Vasconcelos B.C., PhD, Prof (Recife, Pernambuco, Brazil)

Trigeminal|Facial Nerve Trauma

Vesova O.P., ScD, Prof (Kyiv, Ukraine)

Zygoma & Orbital Trauma

Chepurnii Y.V., PhD, Assoc Prof (Kyiv, Ukraine)

Assistant Managing Editor

Szmirnova I.

(Budapest, Hungary)

Books Scan (Radiology)

Babkina T.M., ScD, Prof (Kyiv, Ukraine)

Editorial Board

JANUARY 2020 · VOLUME 4 · ISSUE 1 www.dtjournal.org

Editorial Board

Ankin M.L., ScD, Prof (Kyiv, Ukraine)

Antonyshyn O.M., Prof (Toronto, Ontario, Canada)

Araujo M.M., Prof

(São José dos Campos, São Paulo, Brazil)

Beridze B., PhD (Batumi, Georgia)

Bida V.I., ScD, Prof (Kyiv, Ukraine)

Bunnell A., Assis Prof (Jacksonville, Florida, USA)

Cantero D.R. (Madrid, Spain) Instagram: robles_drc

Chichua Z., ScD, Prof (Tbilisi, Georgia)

Constantini S., Prof (Tel Aviv, Israel)

Doroshenko O.M., ScD, Prof (Kyiv, Ukraine)

Gichka S.G., ScD, Prof (Kyiv, Ukraine)

Guliuk A.G., ScD, Prof (Odessa, Ukraine)

Hala Zakaria, PhD, Assoc Prof (Ras Al Khaimah, UAE)

Horn F., PhD

(Bratislava, Slovak Republic)

Iefymenko V.P., PhD, Assoc Prof (Kyiv, Ukraine)

Ivnev B.B., ScD, Prof (Kyiv, Ukraine)

Kabanova A.A., PhD, Assoc Prof (Vitebsk, Belarus)

Instagram: kabanova.arina

Kabat M., PhD

(Bratislava, Slovak Republic)

Komskyi M.P., ScD, Prof (Dnipro, Ukraine)

Kulbashna Y.A., ScD, Prof (Kyiv, Ukraine)

Lesnukhin V.L., PhD, Assoc Prof (Gothenburg, Sweden)

Lutskaia I.K., ScD, Prof

Laureate of State Prize for Republic of Belarus (Minsk, Belarus)

Lykhota A.M., ScD, Prof (Kyiv, Ukraine)

Maksymcha S.V., PhD, Assoc Prof (Kyiv, Ukraine)

Mazen Tamimi, PhD (Amman, Jordan)

Medvediev V.E., ScD, Prof, Honored Science & Technology Worker of Ukraine (Kyiy, Ukraine)

Pavlenko O.V., ScD, Prof, Honored Science & Technology Worker of Ukraine (Kyiv, Ukraine)

Peredkov K.I., PhD, Assoc Prof (Kyiv, Ukraine)

Petrik M.

(Bratislava, Slovak Republic)

Potapchuk A.M., ScD, Prof, Honored Science & Technology Worker of Ukraine (Uzhhorod, Ukraine) **Protsyk V.S.,** ScD, Prof (Kyiv, Ukraine)

Rahimov C.R., ScD, Prof (Baku, Azerbaijan)

Ruslin M.

(Makassar, Indonesia)

Savychuk O.V., ScD, Prof (Kyiv, Ukraine)

Stanko P., PhD, Prof (Bratislava, Slovakia)

Szabó G., Prof Emeritus (Budapest, Hungary)

Tkachenko P.I., ScD, Prof (Poltava, Ukraine)

Trnka J., PhD, Assoc Prof (Bratislava, Slovak Republic)

Tsekhmister Y.V., ScD, Prof Corresponding Member in NAPS of Ukraine (Kyiv, Ukraine)

Tymofieiev O.O., ScD, Assoc Prof (Kyiv, Ukraine)

Ushko N.O., ScD, Assoc Prof (Kyiv, Ukraine)

Vares Y.E., ScD, Prof (Lviv, Ukraine)

Voronenko Y.V., Academician of NAMS, ScD, Prof, Honored Science & Technology Worker of Ukraine (Kyiv, Ukraine)

Iakovenko L.M., ScD, Prof (Kyiv, Ukraine)

Zaritska V.I., PhD, Assoc Prof (Kyiv, Ukraine)

Jezzini A.A., PhD, Assoc Prof (Beirut, Lebanon)

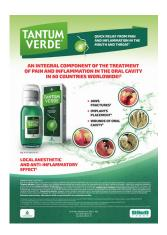

TANTUM VERDE®

INFORMATION LEAFLET for the medicinal product

Composition:

active substance: benzydamine hydrochloride;

100 mL of solution contain benzydamine hydrochloride 0.15 g;

excipients: ethanol 96%, glycerol, methyl parahydroxybenzoate (E 218), flavor (menthol), saccharin, sodium hydrocarbonate, Polysorbate 20, Quinoline Yellow (E 104), Patent Blue V (E 131), purified water.

Dosage form. Oromucosal solution.

Basic physical and chemical properties: a clear green liquid with a typical mint flavor.

Pharmacotherapeutic group. Dental preparations. Other agents for local oral treatment.

ATC code: A01A D02.

Pharmacological properties.

Pharmacodynamics.

Benzydamine is a non-steroidal anti-inflammatory drug (NSAID) with analgesic and antiexudative properties.

Clinical studies have shown that benzydamine is effective in the relief of symptoms accompanying localized irritation conditions of the oral cavity and pharynx. Moreover, benzydamine has anti-inflammatory and local analgesic properties, and also exerts a local anesthetic effect on the oral mucosa.

Pharmacokinetics.

Absorption through the oral and pharyngeal mucosa has been proven by the presence of measurable quantities of benzydamine in human plasma. However, they are insufficient to produce any systemic pharmacological effect. The excretion occurs mainly in urine, mostly as inactive metabolites or conjugated compounds.

When applied locally, benzydamine has been shown to cumulate in inflamed tissues in an effective concentration due to its ability to permeate through the mucous membrane.

Clinical particulars.

Indications.

Symptomatic treatment of oropharyngeal irritation and inflammation; to relieve pain caused by gingivitis, stomatitis, pharyngitis; in dentistry after tooth extraction or as a preventive measure.

Contraindications.

Hypersensitivity to the active substance or to any other ingredients of the product.

Interaction with other medicinal products and other types of interaction.

No drug interaction studies have been performed.

Warnings and precautions.

If sensitivity develops with long-term use, the treatment should be discontinued and a doctor should be consulted to get appropriate treatment.

In some patients, buccal/pharyngeal ulceration may be caused by severe pathological processes. Therefore, the patients, whose symptoms worsen or do not improve within 3 days or who appear feverish or develop other symptoms, should seek advice of a physician or a dentist, as appropriate.

Benzydamine is not recommended for use in patients hypersensitive to acetylsalicylic acid or other non-steroidal anti-inflammatory drugs (NSAIDs).

The product can trigger bronchospasm in patients suffering from or with a history of asthma. Such patients should be warned of this.

For athletes: the use of medicinal products containing ethyl alcohol might result in positive antidoping tests considering the limits established by some sports federations.

Use during pregnancy or breast-feeding

No adequate data are currently available on the use of benzydamine in pregnant and breastfeeding women. Excretion of the product into breast milk has not been studied. The findings of animal studies are insufficient to make any conclusions about the effects of this product during pregnancy and lactation.

The potential risk for humans is unknown.

TANTUM VERDE should not be used during pregnancy or breast-feeding.

Effects on reaction time when driving or using machines When used in recommended doses, the product does not produce any effect on the ability to drive and operate machinery.

Method of administration and doses.

Pour 15 mL of TANTUM VERDE solution from the bottle into the measuring cup and gargle with undiluted or diluted product (15 mL of the measured solution can be diluted with 15 mL of water). Gargle 2 or 3 times daily. Do not exceed the recommended dose.

Children.

The product should not be used in children under 12 years due to a possibility of ingestion of the solution when gargling.

Overdosage.

No overdose has been reported with benzydamine when used locally. However, it is known that benzydamine, when ingested in high doses (hundreds times higher than those possible with this dosage form), especially in children, can cause agitation, convulsions, tremor, nausea, increased sweating, ataxia, and vomiting. Such acute overdose requires immediate gastric lavage, treatment of fluid/salt imbalance, symptomatic treatment, and adequate hydration.

Adverse reactions.

Within each frequency group, the undesirable effects are presented in order of their decreasing seriousness.

Adverse reactions are classified according to their frequency: very common ($\geq 1/10$); common ($\geq 1/100$) to <1/10); uncommon ($\geq 1/1,000$ to <1/100); rare ($\geq 1/10,000$ to <1/1,000); very rare (<1/10,000); frequency unknown (cannot be estimated from the available data).

Gastrointestinal disorders: rare – burning mouth, dry mouth; *unknown* – oral hypesthesia, nausea, vomiting, tongue edema and discoloration, dysgeusia.

Immune system disorders: rare – hypersensitivity reaction, *unknown* - anaphylactic reaction.

Respiratory, thoracic and mediastinal disorders: very rare –laryngospasm; unknown – bronchospasm.

Skin and subcutaneous tissue disorders: uncommon – photosensitivity; *very rare* – angioedema; *unknown* – rash, pruritus, urticaria.

Nervous system disorders: unknown – dizziness, headache. TANTUM VERDE contains methyl parahydroxybenzoate, which can cause allergic reactions (including delayed-type reactions).

Shelf life. 4 years.

Storage conditions.

Do not store above 25°C. Keep out of reach of children.

Packaging.

120 mL of solution in a bottle with a measuring cup; 1 bottle per cardboard box.

Dispensing category.

Over-the-counter medicinal product.

Manufacturer.

Aziende Chimiche Riunite Angelini Francesco A.C.R.A.F. S.p.A., Italy.

Location of the manufacturer and its business address. Via Vecchia del Pinocchio, 22 – 60100 Ancona (AN), Italy.

Date of the last revision of the text.

September 26, 2018.

Information leaflet is

APPROVED by

Order of the

Ministry of Health of Ukraine

No. 636 dated 01.10.2015

Registration Certificate

No. UA/3920/01/01

Subscription in Ukraine

Frequency of the *Journal of Diagnostics and Treatment of Oral and Maxillofacial Pathology*: 12 issues (synonym: numbers) per year.

Subscription index in Ukraine: 60077. Subscription index for Donetsk and Luhansk Regions: 88263.



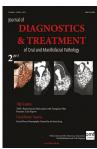

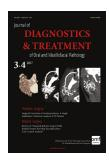

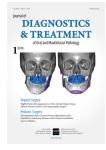







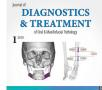

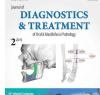





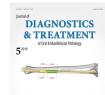















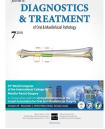









Three ways of individual/institutional subscription of print version of the *Journal*:

- 1. At Ukrposhta post at the territory of Ukraine.
- 2. At the website www.presa.ua.
- 3. At the website www.dtjournal.org (from March 1, 2020).

Issues	Fee in 2020
1 issue	\$ 4 ¹² USD (103 ⁰⁸ UAH)
3 issues	\$ 12 ³⁶ USD (309 ²⁴ UAH)
6 issues	\$ 24 ⁷³ USD (618 ⁴⁸ UAH)
12 issues	\$ 49 ⁴⁷ USD (1,236 ⁹⁶ UAH)

Content of the Volume 4 (Issue 1) 2020

	A1	Publisher & Editorial Office Information
	A2	Editorial Board
	A7	Subscription in Ukraine
	A8	Content & Erratum
Editorial	1	The "Next Generation" of Oral and Maxillofacial Surgeons and the "Next Generation" of Clinical Researchers Evangelos G. Kilipiris
Editorial	2	Impact of Surgeon's Instagram Television (IGTV): A Case of Chimeric Fibula and Soleus Muscle Transplant in a Reconstruction of Cordeiro Type IIIA Total Maxillectomy Defect Olindo Massarelli, Todd C. Hanna, Ivan V. Nagorniak, & Ievgen I. Fesenko
Images in Oral & Maxillofacial Surgery	21	Eagle Syndrome: Symptomatic Elongated Styloid Process Pavlo A. Fedorenko & Tetiana O. Shamova
Images in Oral & Maxillofacial Surgery	22	Parotid Gland Lipoma in a 52-Year-Old Patient Olena O. Ivanchenko & Valentyn H. Demidov
	A9	Future Events
	A10	Submission of Articles
	A13	Association Information
Forthcoming Articles	A14	Orbital Rim Deformity Due to Epidermoid Cyst: Management of the Clinical



Condition

COURTESY

Journal's cover image (virtual surgical planning for a segmental mandibular reconstruction with fibula transplant) is courtesy of Rui P. Fernandes, MD, DMD, FACS, FRCS.

Image was taken from the article: Fernandes RP, Quimby A, Salman S. Comprehensive reconstruction of mandibular defects with free fibula flaps and endosseous implants. *J Diagn Treat Oral Maxillofac Pathol* **2017**;1(1):6–10.



Editorial

The "Next Generation" of Oral and Maxillofacial Surgeons and the "Next Generation" of Clinical Researchers

Evangelos G. Kilipiris

Challenging times have a scientific value. These are occasions a good learner would not miss.

—Ralph Waldo Emerson American essayist and philosopher

The young generation of oral and maxillofacial surgeons through the International Association of Oral and Maxillofacial Surgeons (IAOMS) NextGen (i.e., next generation) community is extremely active and enthusiastic. Among the numerous activities, a very successful full-day program was constructed to meet the top 24th International Conference of Oral and Maxillofacial Surgeons (ICOMS) level, held this year in the magnificent city of Rio de Janeiro, in Brazil between 21 and 25 of May. The Next Level Forum "Pearls in the Career of NextGen," at ICOMS 2019 had a broad spectrum of educational sessions, ranging from expert-led superior training presentations to inspirational stories of young surgeons, and clearly showed - the future of oral and maxillofacial surgery is brilliant.

Having these thoughts and experiences in mind, I'll briefly discuss the philosophy behind the

Journal of Diagnostics and Treatment of Oral and Maxillofacial Pathology.

Training in Oral and Maxillofacial Surgery is designed to prepare young surgeons to care for their future patients. They gain experience in managing complex disease, mastering procedures, and making difficult clinical decisions. All vital tools to appropriately manage and treat oral and maxillofacial disorders.

Furthermore, they must attempt to develop and sustain a broad viewpoint, and be capable of adjusting themselves to the continuous and inevitable progress of the specialty. They must constantly expose themselves to the ever-growing mass of scientific data accumulated by research and systematized by study.

Top quality science must be cultivated and disseminated widely, and the *Journal of Diagnostics* and *Treatment of Oral and Maxillofacial Pathology* provides a great opportunity for those young physicians engaged in oral and maxillofacial surgery research to discuss their objectives openly and frankly with similarly minded colleagues all over the world.

DMD; Director, *DTJournal* Development Department; Thessaloniki, Greece | Bratislava, Slovak Republic

E-mail: varonos@live.co.uk (Evangelos Kilipiris)

Instagram: evangeloskilipiris

Address: Department of Pediatric Neurosurgery and Craniofacial Surgery, Neurocentre, National Institute of Children's Diseases, and Faculty of Medicine Comenius University, 1 Limbova Street, Bratislava 831 01, Slovak Republic.

Tel.: +421 944715632

How to cite this article: Kilipiris EG. The "next generation" of oral and maxillofacial surgeons and the "next generation" of clinical researchers. *J Diagn Treat Oral Maxillofac Pathol* 2020;4(1):1–2.

Paper received 3 January 2020 Accepted 10 January 2020 Available online 31 January 2020

https://dx.doi.org/10.23999/j.dtomp.2020.1.1.
© 2020 OMF Publishing, LLC. This is an open access article under the CC BY license (http://creativecommons.org/licenses/by-nc/4.0/).

Today getting started in clinical research is hard. Large clinical trials attract a lot of the national research funding.² The drive for excellence has contributed to high standards but it has made research harder to do.³ For this reason, it is of paramount importance, the current research leaders to engage junior doctors in the excitement and fulfillment of surgical clinical research. To be apparent that the young oral and maxillofacial surgeon sees himself as both a clinician and a scientist, with the goal to treat patients to the best of his ability.

Motivation and inspiration for research is essential, and the young surgical scientists must be part of these investigatory efforts, if they want to lead and be on the cutting edge, and, yes, I personally believe that they are ready to meet these challenges. However, they must be prepared properly and early to ensure long term success.

Change is the process by which the future invades our lives.

—Alvin Toffler American writer and businessman

REFERENCES

- Murphy P J. Measuring and recording outcome. *Brit J Anaesth* 2012;109:92–8. https://dx.doi.org/10.1093/bja/aes180.
- 2. Crawford Jr FA. Presidential address: thoracic surgery education-responding to a changing environment. *J Thorac Cardiovasc Surg* **2003**;126:1235–42. https://doi.org/10.1016/S0022-5223(03)00814-6.
- 3. Makaroun MS. Meeting the challenge: rejuvenating vascular surgery with the integrated training programs. *J Vasc Surg* **2011**;132:1422–8. https://doi.org/10.1016/j.jvs.2011.01.028.



Editorial

Impact of Surgeon's Instagram Television (IGTV): A Case of Chimeric Fibula and Soleus Muscle Transplant in a Reconstruction of Cordeiro Type IIIA Total Maxillectomy Defect

Olindo Massarelli^a, Todd C. Hanna^{b,*}, Ivan V. Nagorniak^c, & Ievgen I. Fesenko^d

It's time for videos to move forward and evolve.

—Kevin Systrom

Co-founded Instagram and launched IGTV

IGTV, a new option provided by Instagram Inc., was launched in June 20, 2018, i.e. 7 years 8 months after starting parent application—social media. IGTV is both a standalone application and available within an Instagram but only in basic functionality. Four letters of the acronym "IGTV" mean "Instagram Television." Lydia Belanger also described IGTV as a "social-media based television" and "Instagram's new longform video app." 3

Meanwhile, multiple advantageous role of the chimeric flaps in a jaw reconstructive surgeries continues to increase during last three decades. Fibula free flap, being alone an extremely productive workhorse in all types of jaw reconstructions ⁸

including "jaw-in-a-day surgery," can also be successfully used with soleus muscle in a chimeric manner for composite defect reconstructions. ^{10,11}

Combination of the social media's (in our particular case it is Instagram) advantages with IGTV (i.e., a longform video application), and a professional quality recording system¹² can perfectly highlight the operation and bring the surgical tips and tricks from operating room to the internet environment with more than 1 billion users.¹³ The purpose of our editorial is to describe an educational IGTV microvascular surgery video case from both technological and surgical aspect.

IGTV CHIMERIC FLAP CASE

The IGTV video of the maxilla-reconstruction case with a title "Face reconstruction with a chimeric

E-mail: molindo74@gmail.com (Olindo Massarelli) Instagram: dott.olindomassarelli

^b MD, DDS, FACS; Private Surgical Practice:Todd Hanna, MD, DDS, PC. Section Editor–Head & Neck Oncologic Surgery, *DTJournal*; New York, New York, LISA

E-mail: info@toddhannamddds.com (Todd Hanna)

Instagram: doctor.hanna

E-mail: i.i.fesenko@dtjournal.org (levgen Fesenko)

Instagram: dr_eugenfesenko

How to cite this article: Massarelli O, Hanna TC, Ganry L, Nagorniak IV, Fesenko II. Impact of surgeon's Instagram television (IGTV): a case of chimeric fibula and soleus muscle transplant in a reconstruction of Cordeiro type IIIA total maxillectomy defect. *J Diagn Treat Oral Maxillofac Pathol* 2020;4(1):3–20.

Paper received 8 January 2020 Accepted 29 January 2020 Available online 31 January 2020

https://dx.doi.org/10.23999/j.dtomp.2020.1.2.
© 2020 OMF Publishing, LLC. This is an open access article under the CC BY license (http://creativecommons.org/licenses/by-nc/4.0/).

^a MD, PhD, FEBOMFS; Azienda Ospedaliero-Universitaria di Sassari, Sassari, Sardinia, Italy

^c Oral Surgeon, PhD; Private Dental Clinic, Kyiv, Ukraine E-mail: *ivan.nagorniak@gmail.com* (Ivan Nagorniak)

^d Oral Surgeon, PhD; PHEE "Kyiv Medical University"; Managing Editor, *DTJournal*; Kyiv, Ukraine

^{*}Corresponding author's address: 16 East 52nd Street, Suite 1101 New York, NY 10022, United States. Private Surgical Practice: Todd Hanna, MD, DDS, PC.

fibula and soleus transplant" was published by Dr. Hanna on December 18, 2019. It depicts an intraoperative look on 10 consecutive stages (named by the surgeon [T.C.H.] as "Chapters" to emphasize the educational purposes of this IGTV flap case) of the microvascular operation (it lasted 12 hours 9 minutes). A surgery was performed in operating room of a Private Surgical Practice in New York City, New York, United States. Duration of this IGTV video, illustrating a free fibula osteocutaneous flap with soleus muscle as a chimeric flap, reached 4 minutes 42 seconds, and it became a sixth video in an IGTV account of Dr. Hanna (@doctor.hanna).

The 10 steps of the surgery which were presented in the IGTV case are next ones:

- 1. "Chapter 1: The harvest" (Fig 1).
- 2. "Chapter 2: The soleus chimera" (Fig 2).
- 3. "Chapter 3: The osteotomies" (Fig 3).
- 4. "Chapter 4: Orbital mesh. The conformation" (Fig 4).
- 5. "Chapter 5: Model inset. The template" (Fig 5).
- 6. "Chapter 6: Facial inset. The transference" (Fig 6).
- 7. "Chapter 7: Vessel preparation. Bring in the scope" (Fig 7).
- 8. "Chapter 8: The microvascular anastomosis. Slow is smooth, smooth is fast" (Fig 8).
- 9. "Chapter 9: The soft tissue inset. Nasal and oral lining" (Fig 9).
- 10. "Chapter 10: The closure" (Fig 10).

The aim of this chimeric flap case was to reconstruct Cordeiro type IIIA total left maxillectomy defect (after squamous cell carcinoma removal) including the floor of the orbit but sparing the orbital contents. ¹⁴ Type IIIA defect reconstruction included usage of titanium orbital mesh, one L shape, and three X shape mini plates. Virtual surgical planning provided precise position of the osseous components of the chimeric transplant what was noted on post-operative three-dimensional computed tomography (Fig 11). Dental implantation (one zygomatic implant and one anterior implant with bicortical placement) was planned to be performed secondary.

IGTV STATISTICS OF THE CASE

Analysis of the number of views, comments, and

followers after publication the IGTV video case dedicated to microvascular surgery in a surgeon's Instagram account during first 3 weeks is presented in Table 1. From our standpoint the impact of IGTV surgical video can be measured by:

- 1. Number of views.
- 2. Number of comments.
- 3. Number of new connections between surgeons.
- 4. Number of new collaborations related with published topic between specialists who are involved into 1) surgical education/training (finished fellowship programs on the base of the opinion leader's [IGTV account holder] medical institution) or 2) surgeries alone.

DISCUSSION

According to Buntic and Bunke the *chimeric flap* is a flap which is composed of more than one flap each on its own pedicle but with both on a common source pedicle.¹⁵ Despite the myriad of combinations¹⁵ of the chimeric flaps which can be created there are some most popular examples¹⁶ in the reconstruction of composite head and neck defects⁶

Ettyreddy et al¹⁶ analyzed 521 chimeric flaps in the reconstruction of head and neck defects. The leading flap became a chimeric anterolateral thigh flap (N = 213 flaps, i.e. 40.88 percent of flaps), second most popular was subscapular flap (N = 141, i.e. 27.06 percent of flaps), in 16.21 percent of flap cases were chimeric fibulas, 13.24% reached the number of chimeric anterior tibial flap with dorsalis pedis skin paddle.¹⁶ According to their study less than 1% scored such chimeric flaps as rectus abdominis free flap, chimeric groin flap with multiple skin paddles, and a chimeric radial forearm free flap.¹⁶

Upon maxillary reconstruction after oncological surgical defect appears a need to use free flaps with osseous components. And some variations of chimeric fibula perfectly match those requirements:

- Gullwing fibula osteofascial flap and flexor hallucis longus muscle¹⁷ successfully face the challenges of the Cordeiro type II maxillary defects.
- 2. The composite fibula and soleus free transfer for Cordeiro type III total maxillectomy defects. 18,19

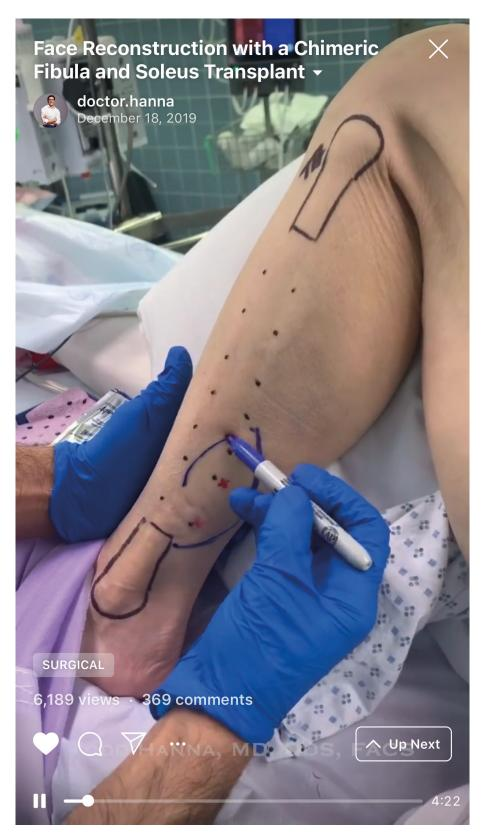

FIGURE 1. Screenshot during the 1st Chapter of the IGTV chimeric transplant case which is dedicated to harvesting of the soleus part of the transplant. Printed with permission and copyrights retained by T.C.H.

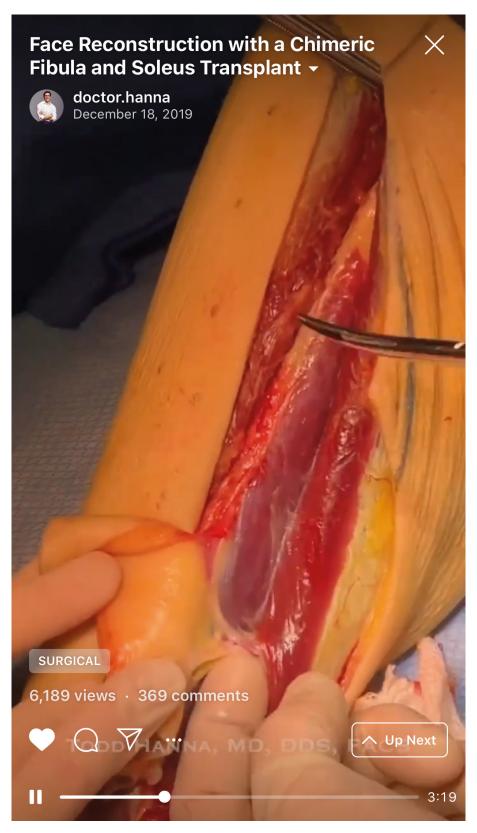

FIGURE 2. Screenshot during the 2nd Chapter of the IGTV chimeric transplant case which is dedicated to harvesting of the soleus part of the transplant. Printed with permission and copyrights retained by T.C.H.

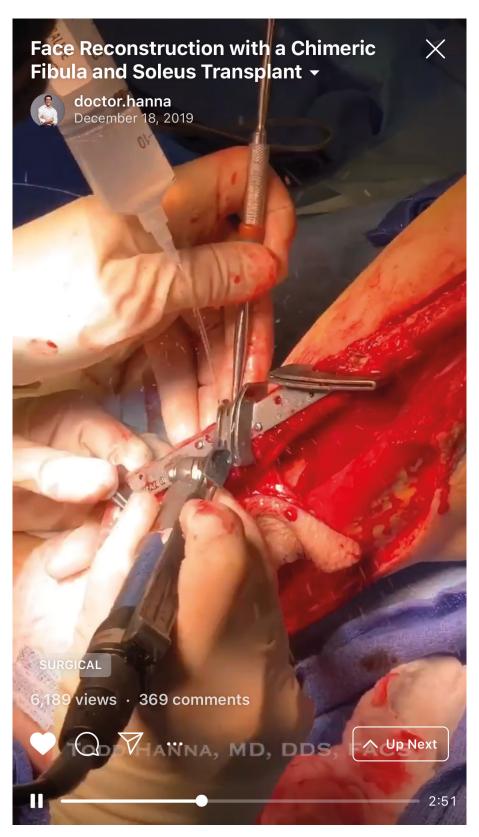

FIGURE 3. Screenshot during the 3rd Chapter of the IGTV chimeric transplant case which is dedicated to segmentation of the fibula. Printed with permission and copyrights retained by T.C.H.

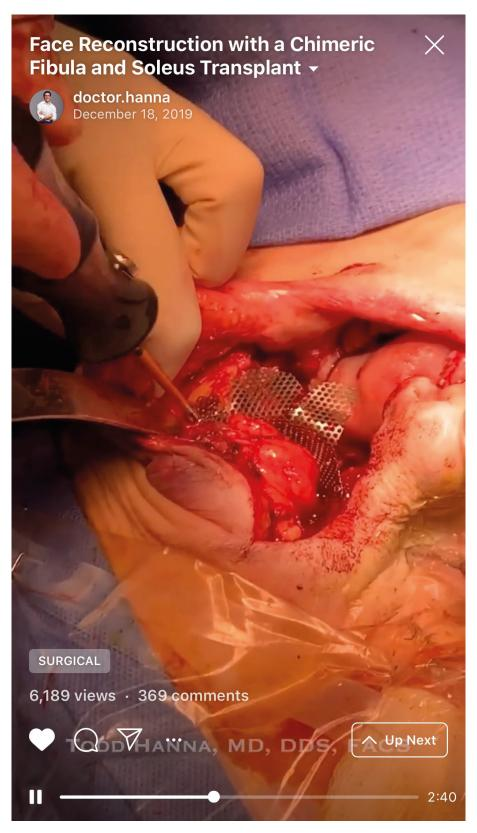

FIGURE 4. Screenshot during the 4th Chapter of the IGTV chimeric transplant case which is dedicated to orbital mesh conformation. Printed with permission and copyrights retained by T.C.H.

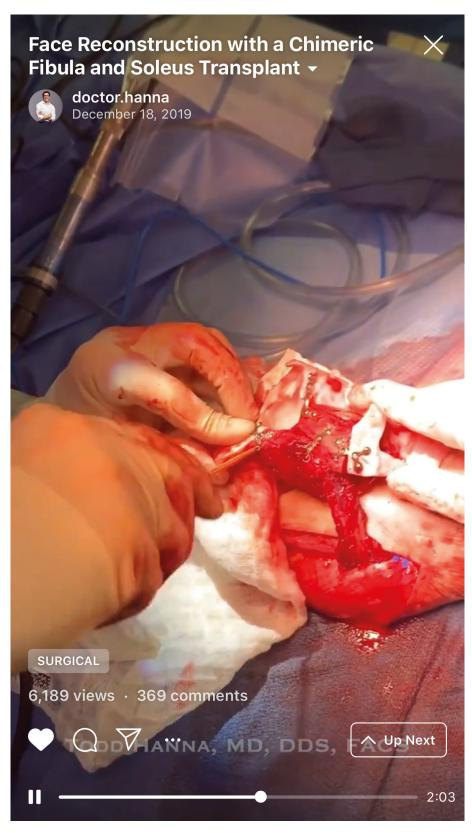

FIGURE 5. Screenshot during the 5th Chapter of the IGTV chimeric transplant case which is dedicated to model inset and template. Printed with permission and copyrights retained by T.C.H.

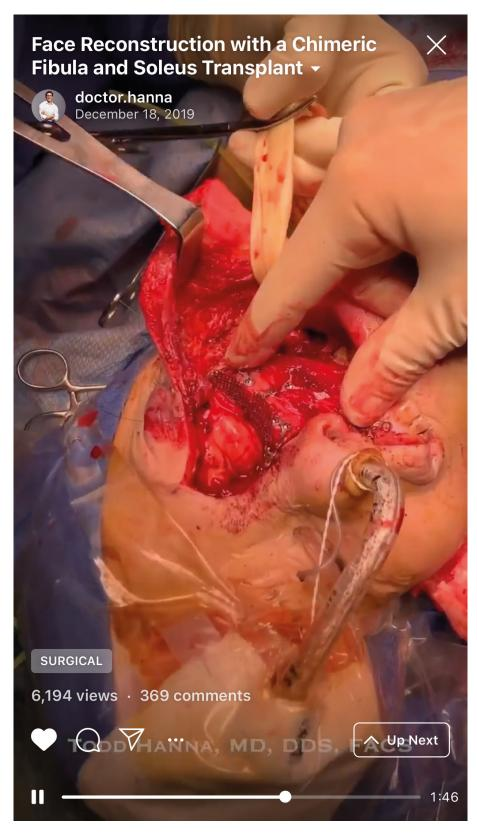

FIGURE 6. Screenshot during the 6th Chapter of the IGTV chimeric transplant case which is dedicated to facial inset and transference. Printed with permission and copyrights retained by T.C.H.

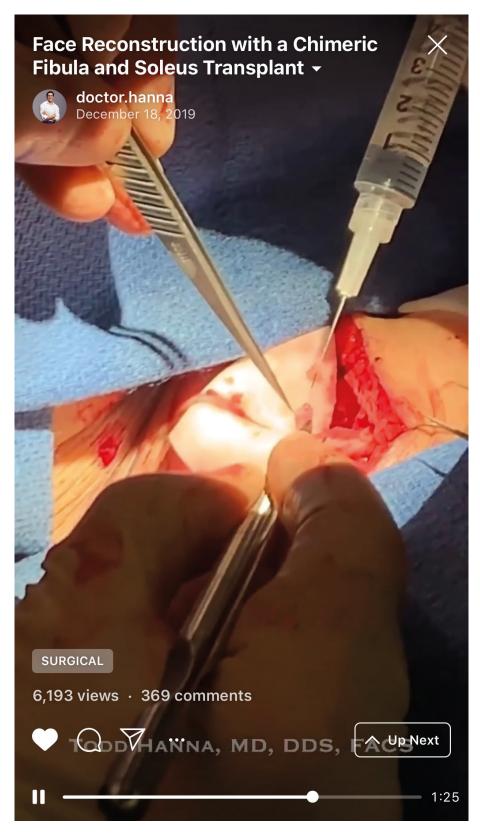

FIGURE 7. Screenshot during the 7th Chapter of the IGTV chimeric transplant case which is dedicated to vessel preparation and bringing in the scope. Printed with permission and copyrights retained by T.C.H.

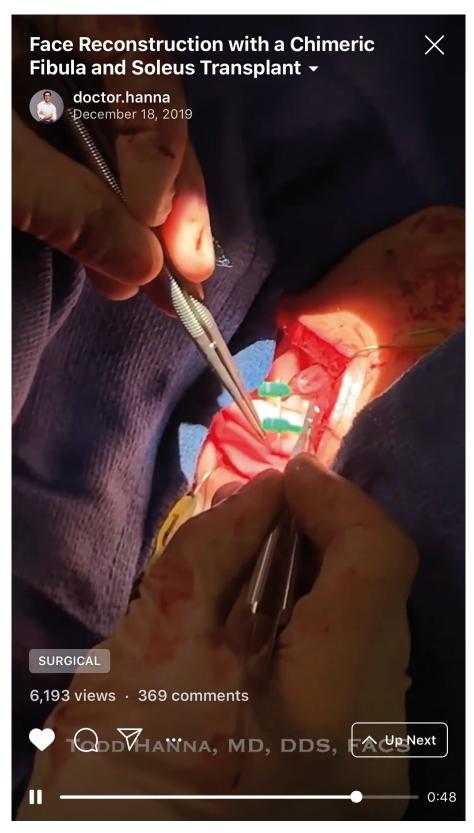

FIGURE 8. Screenshot during the 8th Chapter of the IGTV chimeric transplant case which is dedicated to microvascular anastomosis. Printed with permission and copyrights retained by T.C.H.

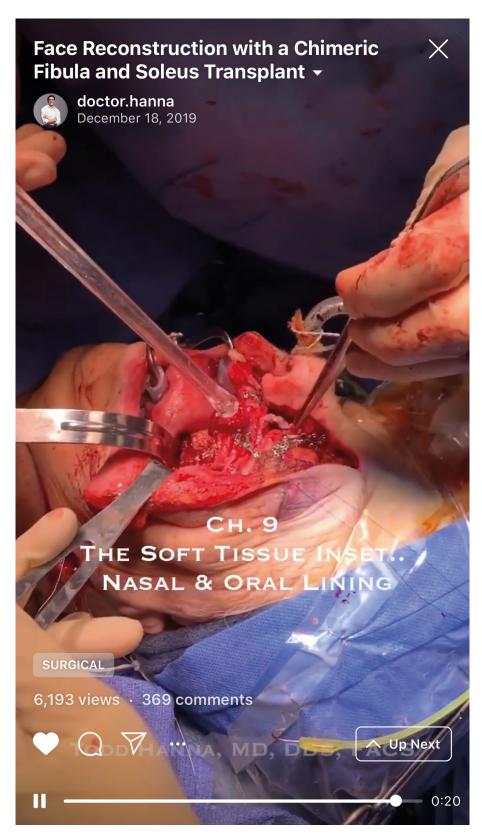

FIGURE 9. Screenshot during the 9th Chapter of the IGTV chimeric transplant case which is dedicated to soft tissue inset, nasal, and oral lining. Printed with permission and copyrights retained by T.C.H.

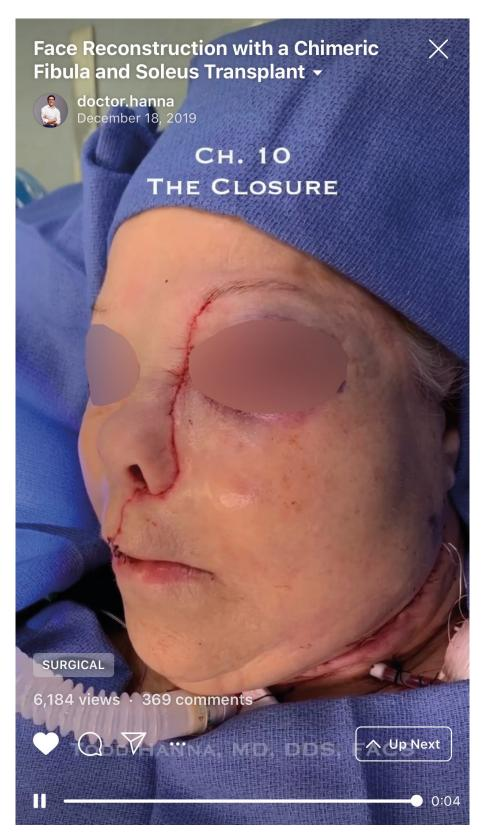

FIGURE 10. Screenshot during the 10th Chapter of the IGTV chimeric transplant case which is dedicated to closure of the facial approach. Printed with permission and copyrights retained by T.C.H.

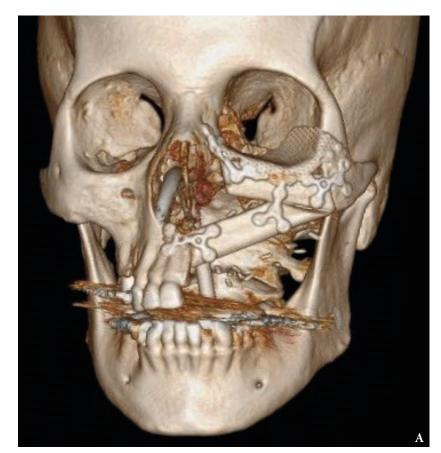

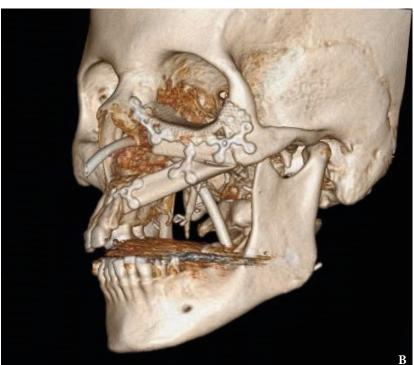

FIGURE 11. Post-operative three-dimensional computed tomography (**A**, **B**). Notes precise position of the osseous components of the chimeric transplant after reconstruction of Cordeiro type IIIA total left maxillectomy defect using virtual surgical planning. Printed with permission and copyrights retained by T.C.H.

TABLE 1. Comparison of the Number of Views,	Comments, and Followers After	r Publication of the IGTV Video Case	Dedicated to Microvascular
Surgery in a Surgeon`s Instagram Account During	g First 3 Weeks.		

Hours/Days From Moment of Post Publication	Number of Views	Number of Comments	Number of Followers
20 hours	4,328	285	22.8K
1 day	4,739	318	The number was not fixed
6 days	5,482	357	The number was not fixed
10 days	5,984	369	22.9K
21 days	6,189	369	22.9K

3. Chimeric lateral supramalleolar artery perforator fibula free flap^{6,20,21} for 1) Cordeiro type IIB, as sandwich flap despite of radial osteocutaneous sandwich flap, and 2) type IV when you want to achieve a prosthetic correction of postenucleation socket syndrome (*synonym*: post-enucleation/evisceration socket syndrome)^{22,23} and you don't want to fill the orbital cavity.

Nokovitch et al¹⁹ emphasized that first description of the fibula flap including the lateral head of the soleus muscle was presented by Baudet et al¹⁸ in 1982. Nokovitch with colleagues clearly described that composite fibula and soleus free transfer serve for better functional and aesthetic outcomes.¹⁹ As it not only restores osseous defect but also obliterates the dead space.¹⁹ Results of Ettinger et al²⁴ proved that chimeric osteomusculocutaneous fibular flap with soleus muscle and skin paddle components can be successfully implemented also in cases of complex ablative defects resulting from advanced-staged the floor of mouth squamous cell carcinomas.

DENTAL IMPLANTS INTO CHIMERIC FLAPS

Comparing four osteocutaneous flaps (fibula, scapula, iliac crest, and radius), Lin et al²⁵ indicated that fibula and iliac crest free flaps have the best characteristics for the dental implantation.

Massarelli et al reported a second ever published results dedicated to chimeric lateral supramalleolar artery perforator fibula free flap for composite head and neck defects, and presented as well their experience of secondary dental implantation into osseous portion of chimeric flap in the reconstruction of mandibular defects.⁶ Two of 10 chimeric-flapmandibles received 10 implants, with 5 implants for each reconstructed mandible.⁶ Ten osseointegrated implants with 43-month and 23-month follow-up showed no lost.⁶

POSSIBILITIES OF IGTV

Comparison of videos' duration in Instagram and IGTV is presented in Table 2. Despite official Instagram, Inc. page does not mention²⁶ the restrictions on posting IGTV videos with different duration for average users and users with "more followers," a lot of sources indicates that the difference does exist (Table 2).^{3,27}

TABLE 2. Comparison of the Video Length Limitations in Instagram and IGTV. 3,27

Application	Type of Post	Duration	Possibility to Save Video	Who Can Post?
	Instagram post 3 seconds – 1 minute		Can be saved	Every user
Instagram Stories Instagram Live	15 seconds per 1 Story	Can be saved in "Highlights" in a user`s profile	Every user	
	Up to 1 hour	Can be saved only to "Archive" and without possibility to be watched by other users	Every user	
IGTV IGTV v		15 seconds – 10 minutes	Can be saved	Every user
	IGTV video	Up to 1 hour	Can be saved	Some users with more followers ^{3,27}

<

Surgical



doctor.hanna

Dr. Todd Hanna, MD, DDS, FACS

Informative educational and valuable footage of cutting edge surgical procedures intended to help people live better lives. Enjoy.

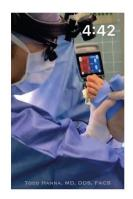

Face Reconstruction with a Chimeric Fibula and Soleus Transplant doctor.hanna

6.1K views · December 18, 2019

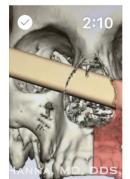

Rebuilding.. Virtual Surgery doctor.hanna

4.1K views · December 9, 2019

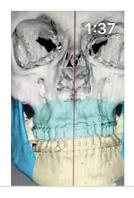

Facial Asymmetry Correction.. Finding the True Facial Midline doctor.hanna

6.5K views · July 1, 2019

A

FIGURE 12. Window (**A**, **B**) which is opened on smartphone screens after clicking on the button "SURGICAL" shows:

- 1. Short description of the topic "Surgical."
- 2. List of all video cases published by the surgeon under that topic with indicated videos ` titles, duration, amount of views, and the dates of publication.

Printed with permission and copyrights retained by T.C.H. (Fig 12 continued on next page.)



Surgical



Facial Asymmetry Correction.. Finding the True Facial Midline

doctor.hanna

6.5K views · July 1, 2019

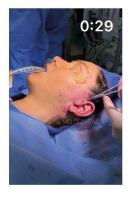

Find out what you do well.. and then do that thing @stay_interesting.

doctor.hanna

233 views · June 7, 2019

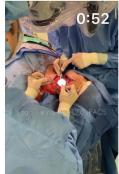

In meticulous fashion.. doctor.hanna

228 views · June 7, 2019

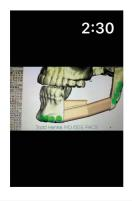

The modified bevel double barrel fibula for mandible reconstruction

doctor.hanna

6K views · May 17, 2019

B

FIGURE 12 (cont'd). Window (**A**, **B**) which is opened on smartphone screens after clicking on the button "SURGICAL" shows:

- 1. Short description of the topic "Surgical."
- 2. List of all video cases published by the surgeon under that topic with indicated videos `titles, duration, amount of views, and the dates of publication.

Printed with permission and copyrights retained by T.C.H.

Window which is opened on smartphone screen after clicking on the button "SURGICAL," which is visualized upon watching Dr. Hanna's IGTV videos (Fig 12), shows: 1) short description of the topic "Surgical" and 2) list of all video cases published by the surgeon under that topic with indicated videos' titles, duration, amount of views, and the dates of publication.

CONCLUSIONS

We remember the words mentioned in one of the editorials' published by Dr. Rod J. Rohrich, editorin-chief of *Plastic and Reconstructive Surgery*, "one picture can be worth 1000 words." And after analysis of this IGTV video chimeric flap case we can affirmatively say that one surgical video with an academic educational approach can be worth 1000 pictures.

If you focus on producing a great experience for anyone, that's how you get big.

—Kevin Systrom
Former CEO of Instagram

PATIENT CONSENT

The patient provided written consent of the use of her images.

REFERENCES

- Monteiro JL, Fesenko II. Every hashtag matters: an importance of that Instagram tool in a life of the peer-reviewed journal. J Diagn Treat Oral Maxillofac Pathol 2019;3:A11. https://dx.doi.org/10.23999/j. dtomp.2019.5.1.
- 2. Parsons J. What is Instagram IGTV and how do you use it effectively? [document on the internet]; October 18, 2018 [cited 2020 Jan 2]. Available from: https://follows.com/blog/2018/10/instagram-igtv-how-use.
- 3. Belanger L. Everything you need to know about IGTV, Instagram's new longform video app. [document on the internet]; June 20, **2018** [cited 2020 Jan 2]. Available from: https://www.entrepreneur.com/article/315476.
- Daya M. Peroneal artery perforator chimeric flap: changing the perspective in free fibula flap use in complex oromandibular reconstruction. *J Reconstr Microsurg* 2008;24:413-8. https://dx.doi. org/10.1055/s-0028-1082891.
- 5. Roan TL, Chen CC, Yu YC, Hsieh JH, Horng SY, Tai HC, Cheng NC, Chien HF, Tang YB. A modified free

- chimeric osteocutaneous fibular flap design for head and neck reconstruction: experience on a series of 10 cases. *Microsurgery* **2013**;33:439-46. https://dx.doi.org/10.1002/micr.22123.
- Massarelli O, Gobbi R, Biglio A, Soma D, Tullio A. Chimeric lateral supramalleolar artery perforator fibula free flap in the reconstruction of composite head and neck defects. *Plast Reconstr Surg* 2014;133:130–6. https://dx.doi.org/10.1097/01.prs.0000435845.33670.64.
- 7. Fernandes RP, Quimby A, Salman S. Comprehensive reconstruction of mandibular defects with free fibula flaps and endosseous implants. *J Diagn Treat Oral Maxillofac Pathol* **2017**;1:6–10. https://doi.org/10.23999/j.dtomp.2017.1.1.
- 8. Hanna TC, Kraus DH. State of the art simultaneous bilateral segmental mandibular reconstruction using a single fibula transplant: discussion of the surgical steps. *J Diagn Treat Oral Maxillofac Pathol* **2019**;3:76–103. http://dx.doi.org/10.23999/j.dtomp.2019.3.2.
- Qaisi M, Kolodney H, Swedenburg G, Chandran R, Caloss R. Fibula jaw in a day: state of the art in maxillofacial reconstruction. *J Oral Maxillofac Surg* 2016;74:1284.e1–1284.e15. http://dx.doi.org/10.1016/j.joms.2016.01.047.
- Kuo YR, Shih HS, Chen CC, Boca R, Hsu YC, Su CY, Jeng SF, Wei FC. Free fibula osteocutaneous flap with soleus muscle as a chimeric flap for reconstructing mandibular segmental defect after oral cancer ablation. *Ann Plast Surg* 2010;64:738–42. http:// dx.doi.org/10.1097/SAP.0b013e3181a72f62.
- 11. Huang YC, Leong CP, Pong YP, Liu TY, Kuo YR. Functional assessment of donor-site morbidity after harvest of a fibula chimeric flap with a sheet of soleus muscle for mandibular composite defect reconstruction. *Microsurgery* **2012**;32:20–5. http://dx.doi.org/10.1002/micr.20955.
- 12. Ganry L, Sigaux N, Ettinger KS, Salman SO, Fernandes RP. Modified GoPro Hero 6 and 7 for intraoperative surgical recording-transformation into a surgeon-perspective professional quality recording system. *J Oral Maxillofac Surg* **2019**;77:1703.e1–1703. e6. http://dx.doi.org/10.1016/j.joms.2019.03.026.
- 13. Tymofieiev OO, Fesenko II, Monteiro JL. DTJournal: Instagram stories metrics. *J Diagn Treat Oral Maxillofac Pathol* **2019**;3:A11. http://dx.doi.org/10.23999/j.dtomp.2019.8.1.
- 14. Cordeiro PG. Classification system for maxillectomy defects. In: De Santis G, Cordeiro PG, Chiarini L, editors. Atlas of mandibular and maxillary reconstruction with the fibula flap. Springer, **2019**:7–9. https://doi.org/10.1007/978-3-030-10684-3_2.
- 15. Buntic R, Bunke HJ. Principles of microvascular free tissue transfer. In: Weinzweig J, editor. Plastic surgery secrets plus. *Elsevier Mosby* **2010**.712–6. https://doi.org/10.1016/B978-0-323-03470-8.X0001-4.
- 16. Ettyreddy AR, Chen CL, Zenga J, Simon LE,

- Pipkorn P. Complications and outcomes of chimeric free flaps: a systematic review. *Otolaryngol Head Neck Surg* **2019**;161:568–75. https://dx.doi.org/10.1177/0194599819844997.
- 17. Mitchell SL, Seth AK, Matros E, Cordeiro PG. Maxillary reconstruction using a gullwing fibula osteofascial flap and flexor hallucis longus muscle. *Plast Reconstr Surg Glob Open* **2018**;6:e1821. http://dx.doi.org/10.1097/GOX.00000000000001821.
- 18. Baudet J, Panconi B, Caix P. The composite fibula and soleus free transfer. *Int J Microsurg* **1982**;4:10.
- 19. Nokovitch L, Davrou J, Bidault F, Devauchelle B, Dakpé S, Vacher C. Vascular anatomy of the free fibula flap including the lateral head of the soleus muscle applied to maxillo-mandibular reconstruction. *Surg Radiol Anat* **2019**;41:447–54. https://doi.org/10.1007/s00276-018-2166-2.
- Sicilia-Castro D, Garcia-Perla A, Infante-Cossio P, GutierrezPerez JL, Gomez-Cia T, Garcia-Perla A. Combined fibula osteoseptocutaneous-lateral supramalleolar flap for reconstruction of composite mandibular defects. *Plast Reconstr Surg* 2003;111:2003–8. https://doi.org/10.1097/01.PRS.0000056833.17907.01.
- 21. Infante-Cossio P, Sicilia-Castro D, Garcia-Perla A, Gutierrez-Perez JL, Gomez-Cia T. Chimeric lateral supramalleolar artery perforator fibula free flap in the reconstruction of composite head and neck defects. *Plast Reconstr Surg* **2014**;134:329e–331e. http://dx.doi.org/10.1097/PRS.0000000000000359.

- 22. Camezind P, Robert PY, Adenis JP. Post-enucleation or evisceration socket syndrome. *Operative Techniques in Oculoplastic, Orbital and Reconstructive Surgery* **2001**;4:48–51. https://doi.org/10.1076/otoo.4.1.48.8490.
- 23. Peralta RJ, Lelli GJ, Zoumalan C. Anophthalmic socket. In: Schmidt-Erfurth U, Kohnen T, editors. Encyclopedia of ophthalmology. Berlin, Heidelberg: Springer, 2013. https://doi.org/10.1007/978-3-642-35951-4.
- 24. Ettinger KS, Ganry L, Fernandes RP. Oral cavity cancer. *Oral Maxillofac Surg Clin North Am* **2019**;31:13–29. https://doi.org/10.1016/j.coms.2018.08.002.
- 25. Lin PY, Lin KC, Jeng SF. Oromandibular reconstruction: the history, operative options and strategies, and our experience. *ISRN Surg* **2011**;2011:824251. https://doi.org/10.5402/2011/824251.
- 26. What are the video upload requirements for IGTV? [document on the internet]; **2020** [cited 2020 Jan 2]. Available from: https://help.instagram.com/1038071743007909.
- 27. Drake A. How long can Instagram videos be? (Post, Story, Live, + IGTV) [document on the internet]; October 17, **2019** [cited 2020 Jan 2]. Available from: https://learn.g2.com/how-long-can-instagram-videos-be.
- 28. Rohrich RJ. Improving letters and viewpoints. *Plast Reconstr Surg* **2005**;115:1201. https://doi.org/10.1097/01.PRS.0000160341.62952.D4.



Section-Images in Oral & Maxillofacial Surgery Camilo Mosquera, DDS, *Editor*

Eagle Syndrome: Symptomatic Elongated Styloid Process

Paylo A. Fedorenko^a & Tetiana O. Shamoya^b







A 60-year-old woman presented to the dental clinic with next complaints during last years: presence of a firm lesion in the projection of the right lateral wall of the oropharynx, periodic discomfort in this area upon eating, and a feeling of tingling. Palpation revealed a non-movable small lesion touching like a bone structure. Three-dimensional computed tomography (Panel A) at the level of cervical spine revealed an abnormal length of a right styloid process (arrow). Its length was 35.2 mm (Panel B, arrow) and the left styloid process reached only 15.6 mm (Panel C, arrow). The variety of treatment strategies were proposed

for "abnormally elongated styloid process" (synonym: Eagle syndrome) cases from first cases published by Dr. Eagle and during last 80 years. But our patient rejected the proposed treatment options (including surgery offered at the hospital) due to lack of serious complaints and after realizing that her case is not a tumor-case. In cases when abnormally elongated styloid process combines with a styloid ligament ossification some authors terms condition as a "stylohyoid syndrome." The variety of symptoms upon Eagle/stylohyoid syndromes gave a right to subdivide them into classical and carotid subtypes. ■ DTJournal

How to cite this article: Fedorenko PA, Shamova TO. Eagle syndrome: symptomatic elongated styloid process. *J Diagn Treat Oral Maxillofac Pathol* 2020;4(1):21.

https://dx.doi.org/10.23999/j.dtomp.2020.1.3. © 2020 OMF Publishing, LLC. This is an open access article under the CC BY license (http://creativecommons.org/licenses/by-nc/4.0/).

^a Oral Surgeon, "Life" Dental Clinic, Kyiv, Ukraine E-mail: *m-news@ukr.net*

ь Radiologist, Medical Center Asklepiy Kyiv, Kyiv, Ukraine E-mail: shamovatatyana@gmail.com



Section-Images in Oral & Maxillofacial Surgery Camilo Mosquera, DDS, *Editor*

| Parotid Gland Lipoma in a 52-Year-Old Patient

Olena O. Ivanchenko^a & Valentyn H. Demidov^b

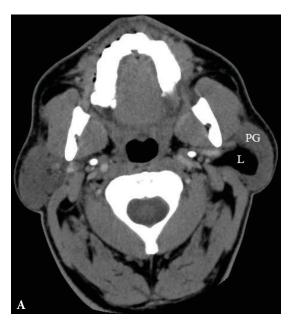

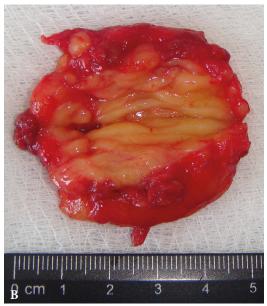

A 52-year-old Caucasian man was referred to hospital with complaints for a painless, slow-growing swelling in the area of left parotid gland during last several years. Disruption of the function of the facial muscles was not observed. Palpation revealed a soft, painless lesion in deep layers of parotid and without symptom of "pseudofluctuation." Contrast-enhanced computed tomography (Panel A) showed well marginated, lower attenuation lipoma (*L*) with –120 Hounsfield Unit values and no contrast enhancement. Tumor was located deeper to the superficial lobe of

the left parotid gland (PG) and was totally enucleated under general anesthesia using a cervicomastoidfascial incision (synonyms: Blair incision and classic parotidectomy incision). A well encapsulated lipoma (Panel B) measured 4.7 cm in a longitudinal direction. Histopathology confirmed the diagnosis due to the presence of simple fat tissue with capsule and helped to distinguish from unusual variants (myxoid lipoma, spindle cell lipoma, liposarcoma). Postoperative period was smooth with no signs of the facial nerve dysfunction. \blacksquare DTJournal

Kyiv Regional Clinical Hospital, Kyiv, Ukraine

How to cite this article: Ivanchenko OO, Demidov VH. Parotid gland lipoma in a 52-year-old patient. *J Diagn Treat Oral Maxillofac Pathol* 2020;4(1):22.

https://dx.doi.org/10.23999/j.dtomp.2020.1.4.
© 2020 OMF Publishing, LLC. This is an open access article under the CC BY license (http://creativecommons.org/licenses/by-nc/4.0/).

^a Radiologist, Regional Diagnostic Center E-mail: alena 0807@ukr.net

b Oral Surgeon, Center of Maxillofacial Surgery and Dentistry E-mail: valentyn.demidov@ukr.net



2020

2021

2020 Principles of Head and Neck Oncology for the OMS

March 6 – 8, 2020 Chicago, Illinois, USA

https://www.aaoms.org/education-research/2020-principles-of-head-and-neck-oncology-for-the-oms

International Symposium on Orthognathic Surgery

April 30 – May 2, 2020 Vienna, Austria

www.iaoms.org/education/vienna2020/registration/registration/

1st ALACIBU and ACOMS International Meeting (1st International Meeting of Latin American Association of Bucomaxillofacial Surgery and American College of Oral & Maxillofacial Surgeons)

June 14 – 17, 2020 Hollywood, Florida, USA

www.acomsalacibu2020.com

25th Congress of the European Association for Cranio-Maxillo-Facial Surgery

September 15 – 18, 2020 Paris, France

www.eacmfs.org

American Association of Oral and Maxillofacial Surgeons: 102nd Annual Meeting, Scientific Sessions and Exhibition

October 5 – 10, 2020 San Antonio, Texas, USA

https://www.aaoms.org/meetings-exhibitions/annual-meeting/102nd-annual-meeting

25th International Conference on Oral and Maxillofacial Surgery (organized by International Association of Oral and Maxillofacial Surgeons)
September 1 – 4, 2021
Glasgow, Scotland, United Kingdom

www.iaoms.org

http://dx.doi.org/10.23999/j.dtomp.2020.1.5.

DTJournal.org

Submission of Articles

Papers for the Publication

- Editorials/guest editorials
- Pictures/videos in oral and maxillofacial surgery (it's a 1-page case without references)
- Case reports/case series
- Original papers
- Surgical/radiological notes
- Reviews/discussions of articles from other journals
- Reports of new equipment, instruments or technical innovations
- · Book reviews
- Letters to the Editor

Article and Abstracts

Article must be written in English.

The authors from the Russian-speaking countries must send an abstract of the article in Russian. The authors from Ukraine must send an abstract of the article in Ukrainian and Russian.

One co-author is denominated as the corresponding author with all contact details:

- Postal address (ZIP code of a country, City, Street, phone and fax number)
- E-mail address

The abstract should include full title of the article, full names and surnames of the co-authors, affiliation, scien¬tific degree, specialty. Also the abstract should include short information about article content: purpose, material and methods, results, conclusions. Example how the Abstract should be looked like the authors can get from the published articles in current issue.

Figures and Tables

Photographs, CT and MRI images, sonograms should be submitted in original with resolution of at least 300 dpi and saved in IPEG or TIFF file format.

Fundings

The authors should indicate the sources of funding that were allocated for the preparation of the article, if such were the case.

Conflicts of Interest

At the end of the article the authors should specify about conflicts of interest (e.g., no conflict of interest).

Role of Co-authors in Writing

After specifying conflicts of interest the role of co-authors in writing of the article (concept and design of the study; material collection, material processing, statistical data processing, writing text, editing, etc.) should be designated.

Patient Consent

Written patient consent should be obtained to publish the clinical images of the patients.

Acknowledgments

The authors can acknowledge the persons or institutions which they helped or useful in writing an article.

The Journal is recommended to use that internet source for the articles preparing according to *Vancouver References Style*: http://libguides.murdoch.edu.au/Vancouver/journal

Examples How to Form a Reference List

List all references in numerical order in the text.

Making a list of references from articles, books, internet links, etc.:

Example for the articles:

Fernandes RP, Quimby A, Salman S. Comprehensive reconstruction of mandibular defects with free fibula flaps and endosseous implants. *J Diagn Treat Oral Maxillofac Pathol* **2017**;1(1):6–10.

Example for the articles with more than three authors:

Neto AMR, Monteiro JL, Borba PM, et al. TMJ's posterolateral dislocation with tympanic plate fracture – case report. *J Diagn Treat Oral Maxillofac Pathol* **2017**;1:59–64.

Example for the articles from the Journal Supplement:

Hammerle CH, Chen ST, Wilson Jr TG. Consensus statements and recommended clinical procedures regarding the placement of implants in extraction sockets. *Int J Oral Maxillofac Implants* **2004**;19(Suppl):26–8.

or

Hammerle CH, Chen ST, Wilson Jr TG. Consensus statements and recommended clinical procedures regarding the placement of implants in extraction sockets. *Int J Oral Maxillofac Implants* **2004**;19:S26–8.

Examples for the book chapters:

Yuen HY, Ahuja AT. Benign clinical conditions in the adjacent neck. In: Sofferman RA, Ahuja AT, editors. Ultrasound of the thyroid and parathyroid glands. Springer, **2012**:229–33.

Example for the books:

Baskin J, Duick D, Levine R. Thyroid ultrasound and ultrasound guided FNA. 2nd ed. New York: Springer; 2008.

Example for the PhD/ScD work (dissertation for candidate/doctor of science):

Borkowski MM. Infant sleep and feeding: a telephone survey of Hispanic Americans. PhD [dissertation]. Mount Pleasant (MI): Central Micihigan University; **2002**.

Kopchak AV. Clinico-biological and biomechanical study of methods for surgical treatment of mandibular fractures. ScD [dissertation]. Kyiv: Bogomolets National Medical University; **2014**.

Example for references in Cyrillic:

Please indicate the language of writing in square brackets [Ukrainian] or [Russian].

Tymofieiev OO. Manual of maxillofacial and oral surgery [Russian]. 5th ed. Kyiv: Chervona Ruta-Turs; 2012.

Tymofieiev OO. Diseases of the salivary glands [Ukrainian]. 1st ed. Lviv: VNTL-Klasyka; 2007.

Examples for the internet links:

Seave A. Elsevier CEO using unique data sets and analytic processes to maintain competitive edge. The Forbes. February 25, 2016. Available at: https://www.forbes.com/sites/avaseave/2016/02/25/elsevier-ceo-using-unique-data-sets-and-analytic-processes-to-maintain-competitive-edge/#1d9e4b3979c2/. Accessed February 25, 2016.

Adult improving access to psychological therapies programme. NHS England. Available from URL:

https://www.england.nhs.uk/mental-health/adults/iapt/ (last accessed 3 March 2017).

McManus S, Meltzer H, Brugha T, et al., editors. Adult psychiatric morbidity in England, 2007: results of a household survey. The NHS Information Centre for health and social care; 2017. Available from URL: http://www.hscic.gov.uk/catalogue/PUB02931/adul-psyc-morb-reshou-sur-eng-2007-rep.pdf (last accessed 3 March 2017).

Example for conference paper in print proceedings:

Christensen S, Oppacher F. An analysis of Koza's computational effort statistic for genetic programming. In: Foster JA, Lutton E, Miller J, Ryan C, Tettamanzi AG, editors. Genetic programming: EuroGP 2002: Proceedings of the 5th European Conference on Genetic Programming; 2002 Apr 3-5; Kinsdale, Ireland. Berlin: Springer; **2002**. p. 182-91.

Example for conference paper from the internet:

Cloherty SL, Dokos S, Lovell NH. Qualitative support for the gradient model of cardiac pacemaker heterogeneity. In: Proceedings of the 2005 IEEE Engineering in Medicine and Biology 27 Annual Conference; 2005 Sep 1-4; Shanghai, China. New York: IEEE; 2005 [cited 2010 Sep 2]. p. 133-6. Available from: IEEE Xplore.

Example for A-V materials (DVD):

Acland RD, presenter. Acland's DVD atlas of human anatomy [DVD]. Baltimore (MD): Lippincott Williams & Wilkins; 2004.

Example for A-V materials (YouTube/Vimeo video):

NRK. Medieval helpdesk with English subtitles [video file]. **2007** Feb 26 [cited 2014 Jan 28]. Available from:http://www.youtube.com/watch?v=pQHX-SjgQvQ

Example for A-V materials (Video recording):

Hillel J, writer. Out of sight out of mind: indigenous people's health in Australia [videorecording]. Bendigo: Video Education Australasia; 2003.

Example for Readers/Study Guides:

Lynch M. God's signature: DNA profiling, the new gold standard in forensic science. Endeavour. 2003;27(2):93-7. Reprinted In: Forensic Investigation (BIO373) unit reader for forensic DNA component. Murdoch (WA): Murdoch University; **2005**.

Example for newspaper articles in print:

Hatch, B. Smoke lingers for those who keep hospitality flowing. Australian Financial Review. 2006 Jul 13: 14.

Example for newspaper article from the internet:

Devlin, H. Neuron breakthrough offers hope on Alzheimer's and Parkinson's. The Times [newspaper on the Internet]. **2010** Jan 28 [cited 2010 Jan 31]. Available from: http://www.timesonline.co.uk/tol/news/science/medicine/article7005401.ece.

Example for conversation citation:

In a conversation with a colleague from the School of Population Health (Jameson LI 2002, oral communication, 7th August)...

Example for e-mail citation:

Smith P. New research projects in gastroenterology [online]. E-mail to Matthew Hart (mh@hospital.wa.gov.au) **2000** Feb 5 [cited 2000 Mar 17].

Spelling and Grammar Check

The article should be 'spell checked' and 'grammar checked'. You can use American or British usage, but do not use mixture of them. Authors for whom English is not their native language should add an editing certificate (the international company that can provide editing is: www.enago.com).

Free Access for All Articles

The journal offers the free access to all articles guiding by the main principle of the journal policy, to give a possibility to colleagues from all countries (even from low-income) to use data for the development of specialties related with Oral and Maxillofacial Area.

Editorial of the Journal independently assigns for the articles Index of the Universal Decimal Classification (UDC) according to the requirements of Higher Attestation Commission of Ukraine and Digital Object Identifier (DOI) according to the international standards.

Questions?

i.i.fesenko@dtjournal.org



UKRAINIAN
ASSOCIATION
FOR MAXILLOFACIAL &
ORAL SURGEONS
Founded in 1996

Mission Statement of the Association

We unite, lead, and develop the maxillofacial community to accelerate theoretical and practical movement forward and improve worldwide.

Address and Contacts

4-A Profesora Pidvysotskogo Street, Kyiv 01103, Ukraine Tel., fax: +38 (044) 528 35 17. E-mail: info.uamos@gmail.com www.uamos.org

January 2020

Officers

Oleksii O. Tymofieiev

(Kyiv, Ukraine)

President

Iryna G. Lisova

(Kharkiv, Ukraine)

Vice President – Salivary Glands Diseases/Tumors

Andrii V. Kopchak

(Kyiv, Ukraine)

Vice President – Jaws Fractures

Liudmyla M. Iakovenko

(Kyiv, Ukraine)

Vice President – Pediatric Maxillofacial Surgery

Volodymyr S. Protsyk

(Kyiv, Ukraine)

Vice President – Head & Neck Oncologic Surgery

Yan E. Vares

(Lviv, Ukraine)

Vice President – Orthognathic Surgery

Olena P. Vesova

(Kyiv, Ukraine)

Vice President – Trigemial/Facial Nerve Trauma

Anatolii G. Guliuk

(Odessa, Ukraine)

Vice President - Cleft Surgery

Natalia O. Ushko

(Kyiv, Ukraine)

Vice President – Graduate Education

Anatolii M. Potapchuk

(Uzhhorod, Ukraine)

Vice President – Postgraduate Education

Kostiantyn Ya. Peredkov

(Kyiv, Ukraine)

Vice President and Secretary-Treasurer

Ievgen I. Fesenko

(Kyiv, Ukraine)

Technical Director

Council

Roman O. Mamonov (Kyiv, Ukraine) Pavlo I. Tkachenko (Poltava, Ukraine)

International Council

Zurab Chichua (Tbilisi, Georgia) Chingiz R. Ragimov (Baku, Azerbaijan) Adnan A. Jezzini (Beirut, Lebanon) Mazen S. Tammimi (Amman, Jordan)



Forthcoming Article: Section–Benign Clinical Conditions: Case Report

Orbital Rim Deformity Due to Epidermoid Cyst: Management of the Clinical Condition

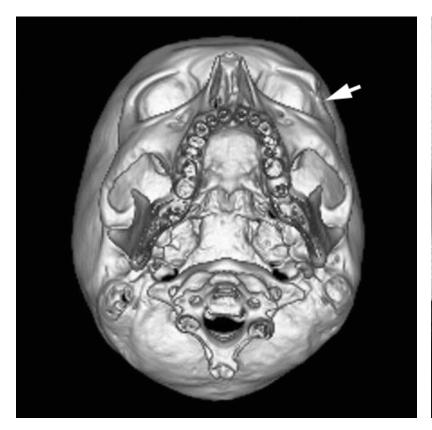

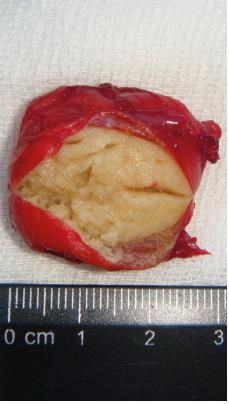





QUICK RELIEF FROM PAIN AND INFLAMMATION IN THE **MOUTH AND THROAT¹**

AN INTEGRAL COMPONENT OF THE TREATMENT **OF PAIN AND INFLAMMATION IN THE ORAL CAVITY** IN 60 COUNTRIES WORLDWIDE!2



- JAWS FRACTURES³
- IMPLANTS PLACEMENT⁴
- WOUNDS OF ORAI **CAVITY**⁵

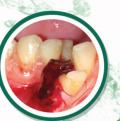



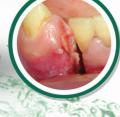

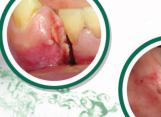



Reg. № UA/3920/01/01

LOCAL ANESTHETIC AND ANTI-INFLAMMATORY **EFFECT¹**

NAME OF THE MEDICINAL PRODUCT. Tantum Verde 0.15% mouthwash. QUALITATIVE AND QUANTITATIVE COMPOSITION. Each 100 ml contains: active ingredient: benzydamine hydrochloride 0.15 g (equivalent to 0.134 g of benzydamine). Therapeutic indications. Ireatment of symptoms such as irritation/inflammation including those associated with pain in the oropharyngeal cavity (e.g. gingivitis, stomatitis and pharyngitis), including those resulting from conservative or extractive dental therapy. Posology and method of administration. Pour 15 ml of Tantum Verde mouthwash into the measuring cup, 2-3 times per day, using it either at full concentration or diluted. If diluted, add 15 ml of water to the graduated cup, Do not exceed the recommended dosage. Contraindications. Hypersensitivity to benzydamine or to any of the excipient. PHARMACOLOGICAL PROPERTIES. Pharmacodynamic properties. Pharmacothreapeutic group: Stomatologic drugs: other agents for local oral treatment. Alt Cocke And 10ADO2. Clinical studies demonstrate that benzydamine is effective in relieving suffering from localised irritation of the mouth and pharyn, in addition, but and the properties. Absorption. Absorption through the oropharyngeal mucosa is demonstrated by the presence of measurable quantities of benzydamine in human plasma. These levels are insufficient to produce systemic effects. <u>Distribution</u>. When applied locally, benzydamine has been shown to accumulate in inflamed tissues where it reaches effective concentrations because of its capacity to penetrate the epithelial lining. Information about medicines. Information for health care professionals for use in professional activities.

1. Інструкція для медичного застосування лікарського засобу Тантум Верде®, розчин для ротової порожнини, РП № UA/3920/01/01, затверджено Наказом Міністерства охорони здоров я України № 636 від 01.10.2015.
2. http://www.angelinipharma.com/wps/wcm/connect/com/home/Angelini+Pharma+in+the+world/

3. Тимофеев А.А. и др. "Ocoбенности гигиены полости рта для профилактики воспалительных осложнений при переломах нижней челюсти". Современная стоматология 2015;1(75):52–8. 4. 4,5. Tymofieiev 0.0. et al Prevention of inflammatory complications upon surgeries in maxillofacial region". J Diagn Treat Oral Maxillofac Pathol. 2017;1:105–12.

Clinical and CT images are courtesy of: levgen Fesenka (Department of Oral & Maxillofacial Surgery, PHEI "Kyiv Medical University", Kyiv, Ukraine), Oleg Mastakov ("SCIEDECE—Scientific Center of Dentistry & Ultrasound Surgery "Kyiv, Ukraine)



