# DTJournal

10<sup>2023</sup>

Journal of Diagnostics and Treatment of Oral and Maxillofacial Pathology









**QUICK RELIEF FROM PAIN** AND INFLAMMATION IN THE **MOUTH AND THROAT<sup>1</sup>** 

### AN INTEGRAL COMPONENT OF THE TREATMENT **OF PAIN AND INFLAMMATION IN THE ORAL CAVITY** IN 60 COUNTRIES WORLDWIDE!2



- JAWS FRACTURES<sup>3</sup>
- IMPLANTS PLACEMENT<sup>4</sup>
- WOUNDS OF ORAI **CAVITY**<sup>5</sup>



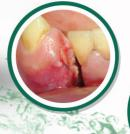

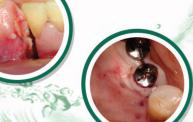





### **LOCAL ANESTHETIC** AND ANTI-INFLAMMATORY **EFFECT<sup>1</sup>**

NAME OF THE MEDICINAL PRODUCT. Tantum Verde 0.15% mouthwash. QUALITATIVE AND QUANTITATIVE COMPOSITION. Each 100 ml contains: active ingredient: benzydamine hydrochloride 0.15 g (equivalent to 0.134 g of benzydamine). Therapeutic indications. Ireatment of symptoms such as irritation/inflammation including those associated with pain in the oropharyngeal cavity (e.g. gingivitis, stomatitis and pharyngitis), including those resulting from conservative or extractive dental therapy. Posology and method of administration. Pour 15 ml of Tantum Verde mouthwash into the measuring cup, 2-3 times per day, using it either at full concentration or diluted. If diluted, add 15 ml of water to the graduated cup, Do not exceed the recommended dosage. Contraindications. Hypersensitivity to benzydamine or to any of the excipient. PHARMACOLOGICAL PROPERTIES. Pharmacodynamic properties. Pharmacothreapeutic group: Stomatologic drugs: other agents for local oral treatment. Alt Cocke And 10ADO2. Clinical studies demonstrate that benzydamine is effective in relieving suffering from localised irritation of the mouth and pharyn, in addition, but and the properties. Absorption. Absorption through the oropharyngeal mucosa is demonstrated by the presence of measurable quantities of benzydamine in human plasma. These levels are insufficient to produce systemic effects. <u>Distribution</u>. When applied locally, benzydamine has been shown to accumulate in inflamed tissues where it reaches effective concentrations because of its capacity to penetrate the epithelial lining.

Information about medicines. Information for health care professionals for use in professional activities.

- 1. Інструкція для медичного застосування лікарського засобу Тантум Верде®, розчин для ротової порожнини, РП № UA/3920/01/01, затверджено Наказом Міністерства охорони здоров я України № 636 від 01.10.2015.
  2. http://www.angelinipharma.com/wps/wcm/connect/com/home/Angelini+Pharma+in+the+world/
- 3. Тимофеев А.А. и др. "Ocoбенности гигиены полости рта для профилактики воспалительных осложнений при переломах нижней челюсти". Современная стоматология 2015;1(75):52–8. 4. 4,5. Tymofieiev 0.0. et al Prevention of inflammatory complications upon surgeries in maxillofacial region". J Diagn Treat Oral Maxillofac Pathol. 2017;1:105–12.

Clinical and CT images are courtesy of: levgen Fesenka (Department of Oral & Maxillofacial Surgery, PHEI "Kyiv Medical University", Kyiv, Ukraine), Oleg Mastakov ("SCIEDECE—Scientific Center of Dentistry & Ultrasound Surgery "Kyiv, Ukraine)





# About the Journal: Aims and Scope

OCTOBER 2023 • VOLUME 7 • ISSUE 10 www.dtjournal.org

#### Official Title

Journal of Diagnostics and Treatment of Oral and Maxillofacial Pathology

#### Standard Abbreviation: ISO 4

J. Diagn. Treat. Oral Maxillofac. Pathol.

#### Acronym

**JDTOMP** 

#### **International Standard Serial Number (ISSN)**

Electronic ISSN 2522-1965

#### Aims & Scope

This is a monthly peer-reviewed oral and maxillofacial surgery journal focused on: microvascular and jaw reconstructive surgery, dental implants, salivary gland tumors/diseases, TMJ lesions, virtual surgical planning, implementation of ultrasonography into the practice of oral and maxillofacial surgeons.

#### **Editorial Board (EB) Composition**

- EB shows significant geographic diversity representing 30 opinion leaders from 13 countries: Brazil, Canada, Colombia, Greece, Hong Kong (SAR, China), India, Israel, Italy, Slovak Republic, Spain, Ukraine, United Arab Emirates, and United States.
- The majority of the EB Members have a discernible publication history in Scopus, Web of Science, and journals with a high impact factor.
- The publication records of all EB members are consistent with the stated scope and published content of the journal.
- The journal has a several full-time professional editors.
- Gender distribution of the editors: 10% women, 90% men, 0% non-binary/other, and 0% prefer not to disclose.

#### **Frequency**

12 issues a year (from January 2020)

#### **Publication History**

2017: 4 issues a year 2018: 4 issues a year

2019: 10 issues a year

From 2020: 12 issues a year

#### **Publishing Model**

Journal of Diagnostics and Treatment of Oral and Maxillofacial Pathology is a fully online-only open access and peer-reviewed publication.

#### **Type of Peer Review**

The journal employs "double blind" reviewing.

#### **Article Publishing Charge (APC)**

The APC in this journal is US \$500 and US \$250 (excluding taxes) depending on the article's type. Details at website: <a href="dtjournal.org">dtjournal.org</a>.

#### 13 Types of Articles Currently Published by the Journal

Editorials/Guest Editorials/Post Scriptum Editorials, Images, Case Reports/Case Series, Original Articles, Review Articles, Discussions, Paper Scans (*synonyms*: Review of Articles, Literature Scan), Book Scans (*synonym*: Book Reviews), Letters to the Editor (*synonym*: Letters), and Viewpoints.

#### State Registration: Ministry of Justice of Ukraine

Registration: Jul 28, 2016 (Certificate: KB № 22251-12151 P) Re-registration: May 21, 2019 (Certificate: KB № 23999-13839 ПР) Re-registration: Aug 10, 2021 (Certificate: KB № 24951-14891 ПР)

#### Co-Founders

- Shupyk National Healthcare University of Ukraine (formerly known as Shupyk National Medical Academy of Postgraduate Education).
- 2. Private Higher Educational Establishment "Kyiv Medical University."
- 3. OMF Publishing, Limited Liability Company.

#### **Publisher**

OMF Publishing, LLC is an academic publisher focused on medical and linguistic sciences.

Address: 13-A Simferopolska Street, office 121, Kyiv 02096, Ukraine.

#### **Crossref Membership**

OMF Publishing, LLC is a member of Publishers International Linking Association, Inc. which doing business as a Crossref. OMF Publishing`s active membership: From February 2017 to present.

#### Official Journal of the Association

Ukrainian Association for Maxillofacial and Oral Surgeons

### **Ukrainian Association for Maxillofacial and Oral Surgeons (UAMOS)**

Address: 4-A Profesora Pidvysotskoho Street, Kyiv01103, Ukraine. Tel., fax: +38 044 528 35 17.

Website: uamos.org.

© 2023 OMF PUBLISHING, LLC

# **Editorial Board**

**Editor in Chief** 

Oleksii O. Tymofieiev, ScD Kyiv, Ukraine

**Deputy Editor in Chief** 

Rui P. Fernandes, MD, DMD, FACS, FRCS(Ed) Jacksonville, Florida, United States

**Section Editors** 

Bone Augmentation Techniques

Nardy Casap, MD, DMD Jerusalem, Israel

**Business** 

Ivan V. Nagorniak, MSc, PhD Kyiv, Ukraine

Craniofacial Deformities

Sunil Richardson, MDS Nagercoil, Tamil Nadu, India

**Facial Feminization Surgery** 

Kyle Keojampa, MD, FACS Los Angeles, California, United States

Facial Plastic Surgery

Tirbod Fattahi, MD, DDS, FACS Jacksonville, Florida, United States Head & Neck Oncologic Surgery

Todd C. Hanna, MD, DDS, FACS New York, New York, United States

Head & Neck Radiology

Anil T. Ahuja, MBBS, MD, FRCR, FHKCR, FHKAM Hong Kong, SAR, China

**Images** 

Camilo Mosquera, DDS Bogotá, D.C., Colombia

Orthognathic Surgery

Mario Brinhole São Paolo, São Paolo, Brazil

Robotic Surgery

Salam O. Salman, MD, DDS, FACS Jacksonville, Florida, United States

TMJ Lesions/Disorders

Belmiro C. Vasconcelos, DDS, PhD Recife, Pernambuco, Brazil

#### **Editorial Board Members**

Oleh M. Antonyshyn, MD, FRCS(C)

Toronto, Ontario, Canada

Anthony M. Bunnell, MD, DMD, FACS

Jacksonville, Florida, United States

Nur A. Hatab, DMD, PhD

Ras Al Khaimah, United Arab Emirates

Michael T. Kase, DMD

Birmingham, Alabama, United States

Andrey V. Kopchak, ScD

Kyiv, Ukraine

Olindo Massarelli, MD, PhD, FEBOMFS

Sassari, Italy

Anastasiya Quimby, DDS, MD Fort Lauderdale, Florida, United States

Daniel Robles Cantero, DDS, MSc

Madrid, Spain

Peter Stanko, MD, PhD

Bratislava, Slovak Republic

Rostyslav M. Stupnytskyi, ScD

Kyiv, Ukraine

Olexander O. Tymofieiev, ScD

Kyiv, Ukraine

Natalia O. Ushko, ScD

Kyiv, Ukraine

Andrew Yampolsky, DDS, MD

Philadelphia, Pennsylvania, United States

Web & Social Media Editor

João L. Monteiro, DDS

Boston, Massachusetts, United States

**Director, Journal Development** Department

Evangelos G. Kilipiris, DMD

Thessaloniki, Greece | Bratislava, Slovak Republic

**Resident Ambassador** 

John M. Le, MD, DDS Birmingham, Alabama, United States **Managing Editor** 

Ievgen I. Fesenko, PhD

Kyiv, Ukraine



### TANTUM VERDE®

# INFORMATION LEAFLET for the medicinal product

#### Composition:

active substance: benzydamine hydrochloride;

100 mL of solution contain benzydamine hydrochloride 0.15 g;

excipients: ethanol 96%, glycerol, methyl parahydroxybenzoate (E 218), flavor (menthol), saccharin, sodium hydrocarbonate, Polysorbate 20, Quinoline Yellow (E 104), Patent Blue V (E 131), purified water.

#### Dosage form. Oromucosal solution.

Basic physical and chemical properties: a clear green liquid with a typical mint flavor.

**Pharmacotherapeutic group.** Dental preparations. Other agents for local oral treatment.

ATC code: A01A D02.

#### Pharmacological properties.

Pharmacodynamics.

Benzydamine is a non-steroidal anti-inflammatory drug (NSAID) with analgesic and antiexudative properties.

Clinical studies have shown that benzydamine is effective in the relief of symptoms accompanying localized irritation conditions of the oral cavity and pharynx. Moreover, benzydamine has anti-inflammatory and local analgesic properties, and also exerts a local anesthetic effect on the oral mucosa.

#### Pharmacokinetics.

Absorption through the oral and pharyngeal mucosa has been proven by the presence of measurable quantities of benzydamine in human plasma. However, they are insufficient to produce any systemic pharmacological effect. The excretion occurs mainly in urine, mostly as inactive metabolites or conjugated compounds.

When applied locally, benzydamine has been shown to cumulate in inflamed tissues in an effective concentration due to its ability to permeate through the mucous membrane.

#### Clinical particulars.

#### Indications.

Symptomatic treatment of oropharyngeal irritation and inflammation; to relieve pain caused by gingivitis, stomatitis, pharyngitis; in dentistry after tooth extraction or as a preventive measure.

#### Contraindications.

Hypersensitivity to the active substance or to any other ingredients of the product.

## Interaction with other medicinal products and other types of interaction.

No drug interaction studies have been performed.

#### Warnings and precautions.

If sensitivity develops with long-term use, the treatment should be discontinued and a doctor should be consulted to get appropriate treatment.

In some patients, buccal/pharyngeal ulceration may be caused by severe pathological processes. Therefore, the patients, whose symptoms worsen or do not improve within 3 days or who appear feverish or develop other symptoms, should seek advice of a physician or a dentist, as appropriate.

Benzydamine is not recommended for use in patients hypersensitive to acetylsalicylic acid or other non-steroidal anti-inflammatory drugs (NSAIDs).

The product can trigger bronchospasm in patients suffering from or with a history of asthma. Such patients should be warned of this.

For athletes: the use of medicinal products containing ethyl alcohol might result in positive antidoping tests considering the limits established by some sports federations.

*Use during pregnancy or breast-feeding* 

No adequate data are currently available on the use of benzydamine in pregnant and breastfeeding women. Excretion of the product into breast milk has not been studied. The findings of animal studies are insufficient to make any conclusions about the effects of this product during pregnancy and lactation.

The potential risk for humans is unknown.

TANTUM VERDE should not be used during pregnancy or breast-feeding.

Effects on reaction time when driving or using machines When used in recommended doses, the product does not produce any effect on the ability to drive and operate machinery.

#### Method of administration and doses.

Pour 15 mL of TANTUM VERDE solution from the bottle into the measuring cup and gargle with undiluted or diluted product (15 mL of the measured solution can be diluted with 15 mL of water). Gargle 2 or 3 times daily. Do not exceed the recommended dose.

#### Children.

The product should not be used in children under 12 years due to a possibility of ingestion of the solution when gargling.

#### Overdosage.

No overdose has been reported with benzydamine when used locally. However, it is known that benzydamine, when ingested in high doses (hundreds times higher than those possible with this dosage form), especially in children, can cause agitation, convulsions, tremor, nausea, increased sweating, ataxia, and vomiting. Such acute overdose requires immediate gastric lavage, treatment of fluid/salt imbalance, symptomatic treatment, and adequate hydration.

#### Adverse reactions.

Within each frequency group, the undesirable effects are presented in order of their decreasing seriousness.

Adverse reactions are classified according to their frequency: very common ( $\geq$  1/10); common ( $\geq$  1/100 to <1/10); uncommon ( $\geq$  1/1,000 to <1/100); rare ( $\geq$  1/10,000 to <1/1,000); very rare (<1/10,000); frequency unknown (cannot be estimated from the available data).

Gastrointestinal disorders: rare – burning mouth, dry mouth; unknown – oral hypesthesia, nausea, vomiting, tongue edema and discoloration, dysgeusia.

*Immune system disorders: rare* – hypersensitivity reaction, *unknown* - anaphylactic reaction.

Respiratory, thoracic and mediastinal disorders: very rare –laryngospasm; unknown – bronchospasm.

*Skin and subcutaneous tissue disorders: uncommon* – photosensitivity; *very rare* – angioedema; *unknown* – rash, pruritus, urticaria.

Nervous system disorders: unknown – dizziness, headache. TANTUM VERDE contains methyl parahydroxybenzoate, which can cause allergic reactions (including delayed-type reactions).

Shelf life. 4 years.

#### Storage conditions.

Do not store above 25°C. Keep out of reach of children.

#### Packaging.

120 mL of solution in a bottle with a measuring cup; 1 bottle per cardboard box.

#### Dispensing category.

Over-the-counter medicinal product.

#### Manufacturer.

Aziende Chimiche Riunite Angelini Francesco A.C.R.A.F. S.p.A., Italy.

Location of the manufacturer and its business address. Via Vecchia del Pinocchio, 22 – 60100 Ancona (AN), Italy.

#### Date of the last revision of the text.

September 26, 2018.

Information leaflet is

APPROVED by

Order of the

Ministry of Health of Ukraine

No. 636 dated 01.10.2015

**Registration Certificate** 

No. UA/3920/01/01

# Our Supporters

OCTOBER 2023 • VOLUME 7 • ISSUE 10 www.dtjournal.org



**FIGURE.** Evangelos G. Kilipiris, MD, DMD from the National Institute of Children's Diseases and Faculty of Medicine at Comenius University, Bratislava, Slovak Republic. A kind support of Dr. Kilipiris during the 5 years at the position of Director, Journal Development Department helped our journal to move forward and to evolve. An honorary plaque was presented to him on behalf of the Chief Editor with words "To a Founding Director, Author of Multiple Articles and Reviews, Great Thanks and Appreciation." Photo was taken on November 23, 2021.

# Content

of the Volume 7 • Issue 10 • October 2023

- A1 Publisher & Editorial Office Information
- A2 Editorial Board
- A5 Our Supporters
- A6 Content, Courtesy, & Erratum

**EDITORIAL** 

115 Penetrating Trauma and Facial Fractures: Topics that Cannot Be Ignored During Wartime, A New Section Editor

Ievgen I. Fesenko

ORIGINAL RESEARCH

120 Potentiometric Examination of Patients with Chronic Odontogenic Maxillary Sinusitis in the Presence of Galvanic Pathology
Oleksii O. Tymofieiev & Andrii M. Cherednichenko



#### **COURTESY**

*Journal*'s cover image (virtual surgical planning for a segmental mandibular reconstruction with fibula transplant) is courtesy of Rui P. Fernandes, MD, DMD, FACS, FRCS.

Image was taken from the article: Fernandes RP, Quimby A, Salman S. Comprehensive reconstruction of mandibular defects with free fibula flaps and endosseous implants. *J Diagn Treat Oral Maxillofac Pathol* **2017**;1(1):6–10.

https://doi.org/10.23999/j.dtomp.2017.1.1



#### **EDITORIAL**

# Penetrating Trauma and Facial Fractures: Topics that Cannot Be Ignored During Wartime, A New Section Editor

levgen I. Fesenko

#### **ABSTRACT**

The development of a peer-reviewed journals in the profile of oral and maxillofacial surgery is impossible without the leadership of professionals in each of the sections. One such section is the trauma section. In the conditions of a large-scale war on the European continent and numerous military conflicts of varying intensity in many parts of the globe, the experience of surgeons in the treatment of combat, explosive and gunshot injuries is one of the most relevant areas of head and neck surgery. Among the many types of injuries of the maxillofacial area, fractures of the mandible remain one of the most numerous conditions. In this paper, we will present to your attention a new section and its founding editor, namely Professor Coulthard.

**Keywords:** Penetrating trauma, soft tissues injury, gunshot injury, mandible fracture, facial bones fractures.

Managing Editor, JDTOMP, Kyiv, Ukraine.

Correspondence: Editorial office, Journal of Diagnostics and Treatment of Oral and Maxillofacial Pathology (JDTOMP), OMF Publishing LLC. 13-A Simferopolska Street, office 121, Kyiv 02096, Ukraine. E-mail: i.i.fesenko@dtjournal.org (levgen Fesenko) ORCID: https://orcid.org/0000-0002-8901-1632

**Please cite this article as:** Fesenko II. Penetrating trauma and facial fractures: topics that cannot be ignored during wartime, a new section editor. J Diagn Treat Oral Maxillofac Pathol 2023;7(10):115–119.

Paper received 13 September 2023 Accepted 27 October 2023 Available online 31 October 2023

https://doi.org/10.23999/j.dtomp.2023.10.1

© 2023 OMF Publishing LLC. This is an open access article under the CC BY license (https://creativecommons.org/licenses/by-nc/4.0/).

A leader is one who knows the way, goes the way, and shows the way.

—John C. Maxwell

American author, speaker, and pastor

Multiple papers dedicated to adult and pediatric trauma were published in 2022 and 2023.<sup>1–10</sup> With the beginning of a large-scale war on European continent in 2022, the number of articles devoted to penetrating wounds of the head and neck began to increase.<sup>4</sup> Some authors publish wounds received in the war,<sup>4</sup> for other authors the subject of penetrating injuries<sup>10</sup> became even more relevant in hostilities on different continents and epidemic of gunshot violence<sup>11</sup>. A lot of unsolved problems remains in such topics as gunshot and non-gunshot maxilla and mandible fractures (Fig 1), in the management of

the wounds of the soft tissues. According to Breeze and colleagues (2011) and Rehman and colleagues (2023), the mandible is the most likely structure of the maxillofacial complex to be injured during combat-related trauma. <sup>12,13</sup> Moreover, new challenges have arisen in trauma related to the use of new types of weapons, in particular drone attacks. <sup>14</sup>

The prestigious peer-reviewed journals in our specialty typically have sections devoted to trauma. For example, "Craniomaxillofacial Trauma" in the Journal of Oral and Maxillofacial Surgery and "Trauma" section in the International Journal of Oral and Maxillofacial Surgery. Some publications are so focused on the publication of articles devoted to head and neck injuries that this positioning is even included in their title, such as the journal Craniomaxillofacial Trauma & Reconstruction.

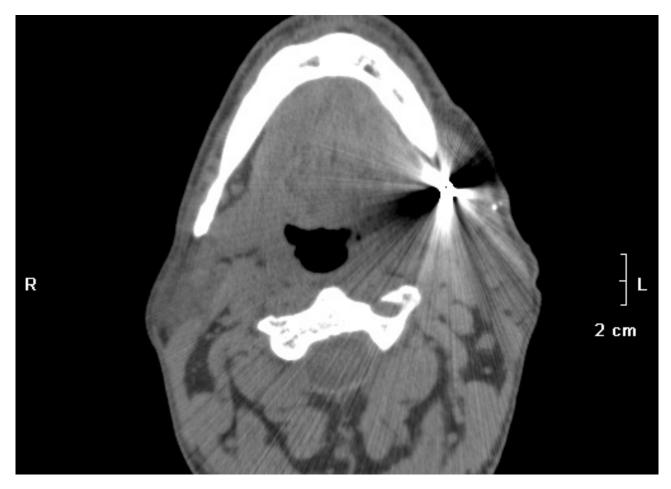

**FIGURE 1.** Axial multi-slice computed tomography scan shows condition of tissues in the region of compound fracture of the mandible. A 51-year-old male with a gunshot marginal mandibular fracture on the left and foreign body located in the fracture area. R, right; L, left. Printed with permission and copyrights retained by I.I.F.

That is why we dared to create a profile section on oral and maxillofacial trauma and invite to the position of editor of the section a person who would be able to successfully manage manuscripts on this topic. There could be no better professional for this position than Professor Coulthard (Fig 2). Paul Coulthard, BDS MDS PhD MFGDP(UK) FDSRCS(Eng) FDSRCS(OS) FDSRCPS(Glas) FFDTRCS(Ed) FDSRCS(Ed) FCGDent is a Professor of Oral and Maxillofacial Surgery in London, United Kingdom.

Other positions and affiliation of Professor Coulthard are:

- Honorary Consultant in Oral Surgery with Barts Health NHS Trust, London, England.
- Honorary Dental Consultant Advisor to the Office of the Chief Dental Officer, NHS England and NHS Improvement 2020-2024.
- Faculty of Medicine and Dentistry Queen Mary University of London.

It is difficult to find another professional with

such extensive editorial experience as the Professor Coulthard. He has been an Editor with the *Cochrane Collaboration Oral Health Group* since 2002, Editorin-Chief of the *Oral Surgery* (a journal of the British Association of Oral Surgeons) in 2013-2018 and was a founding Editorial Board Member of the *International Journal of Surgery* in 2002-2018.

During the seven-year period of our *Journal*'s existence, we published a certain number of articles devoted to various types of traumatic injuries, both soft tissues and bone structures. <sup>15–18</sup> So, we are extremely delighted and honored to continue to develop this trauma research direction under the leadership of Professor Coulthard and invite authors to cooperate.

Thank you for the opportunity to contribute to the DT

Journal as Founding Section Editor!

—Professor Paul Coulthard

London, United Kingdom

Personal email communication as of

September 8, 2023



**FIGURE 2.** Professor Paul Coulthard, United Kingdom.

#### **REFERENCES (18)**

- 1. Shamova TO, Blyzniuk VP. Gunshot fracture of the mandible. *J Diagn Treat Oral Maxillofac Pathol* **2022**;6(4):65–6.
  - https://doi.org/10.23999/j.dtomp.2022.4.3
- 2. Rybak VA. Severe self-inflicted gunshot wound of the face. *J Diagn Treat Oral Maxillofac Pathol* **2022**;6(4):63–4.
  - https://doi.org/10.23999/j.dtomp.2022.4.2
- 3. Hajibandeh J, Peacock ZS. Pediatric mandible fractures. *Oral Maxillofac Surg Clin North Am* **2023**;35(4):555–62.
  - https://doi.org/10.1016/j.coms.2023.05.001
- 4. Gybalo RV, Lurin IA, Safonov V, et al. Retained bullet in the neck after gunshot wounds to the chest and arm in combat patient injured in the war in Ukraine: a case report. *Int J Surg Case Rep* **2022**;99:107658. https://doi.org/10.1016%2Fj.ijscr.2022.107658
- Meara DJ. Applications of maxillomandibular fixation, occlusal guidance, and jaw physiotherapy in the management of fractures of the mandible. *Otolaryngol Clin North Am* 2023;56(6):1113–23. https://doi.org/10.1016/j.otc.2023.07.001
- Kosakowski M, Kanabar M, Hosi K, et al. Mandible fracture patterns in an urban level 1 trauma center: older, more female, lower kinetic energy. *J Oral Maxillofac Surg Med Pathol* 2023;35(6):508–12. https://doi.org/10.1016/j.ajoms.2023.04.002
- Datta N, Tatum SA. Reducing risks for midface and mandible fracture repair. *Facial Plast Surg Clin North Am* 2023;31(2):307–14. https://doi.org/10.1016/j.fsc.2023.01.014
- Raidoo P, Manzie T, Nathan Vujcich N, et al. Rigid versus non-rigid fixation for bilateral angle of mandible fractures: a 10 year perspective. *Adv Oral Maxillofac Surg* 2022;8:100374. https://doi.org/10.1016/j.adoms.2022.100374
- 9. Naser ZJ, Aukerman W, Tretter J, Morrissey S. Traumatic superficial temporal artery pseudoaneurysm management following mandible fracture. *Trauma Case Rep* **2023**;43:100753. https://doi.org/10.1016/j.tcr.2023.100753
- 10. Hamilton JM, Chan TG, Moore CE. Penetrating head and neck trauma: a narrative review of evidence-based evaluation and treatment protocols. *Otolaryngol Clin North Am* **2023**;56(6):1013–25.

#### https://doi.org/10.1016/j.otc.2023.05.006

- 11. Adams D. Is gun violence an epidemic in the U.S.? Experts and history say it is [document on the internet]; 29 Jun 2023 [cited 21 Dec 2023]. Available from:
  - https://www.npr.org/2023/06/29/1184731316/gunviolence-epidemic-suicide-mass-shooting-public-health-emergency-chicago
- Rehman U, Shemie M, Sarwar MS, et al. The reconstruction of mandible defects in war injuries: systematic review and meta-analysis. *Craniomaxillofac Trauma Reconstr* 2023;0(0). https://doi.org/10.1177/19433875231198947
- 13. Breeze J, Gibbons AJ, Hunt NC, et al. Mandibular fractures in British military personnel secondary to blast trauma sustained in Iraq and Afghanistan. *Br J Oral Maxillofac Surg* **2011**;49(8):607–11. https://doi.org/10.1016/j.bjoms.2010.10.006
- 14. Pannett R, Timsit A, Stern DL et al. Ukraine live briefing: Drones attack Kyiv, officials say; Zelensky pushes for 'modern air defense systems' [document on the internet]; 18 Dec 2022 [cited 21 Dec 2023]. Available from:

  https://www.washingtonpost.com/world/2022/12/18/russia-ukraine-war-latest-updates/
- 15. Neto AMR, Monteiro JL, Borba PM, Melo AR, Barbosa LM, Vasconcelos BC. TMJ's posterolateral dislocation with tympanic plate fracture case report. *J Diagn Treat Oral Maxillofac Pathol* **2017**;1(2):59–64. https://doi.org/10.23999/j.dtomp.2017.2.2
- Dammling C, Le JM, Aljadeff L, Jones JGA. Ogilvie M, Morlandt AB. An unusual presentation of a neck mass traumatic pseudoaneurysm following third molar surgery: a case report. *J Diagn Treat Oral Maxillofac Pathol* 2023;7(8):87–93. https://doi.org/10.23999/j.dtomp.2023.8.1
- 17. Shamova TO, Pavlenko RA. Post-traumatic facial and intracranial emphysema. *J Diagn Treat Oral Maxillofac Pathol* **2020**;4(5):95–6. https://doi.org/10.23999/j.dtomp.2020.5.2
- 18. Kopchak AV, Romanova AY, Mykhailenko OV. Detection of titanium particles in soft tissues adjacent to the fixators in patients with facial fractures and bone defects. *J Diagn Treat Oral Maxillofac Pathol* **2018**;2(1):25–42.
  - https://doi.org/10.23999/j.dtomp.2018.1.9



#### РЕДАКЦІЙНА СТАТТЯ

UKRAINIAN LANGUAGE

# Наскрізні травми та переломи кісток обличчя – теми, які не можна ігнорувати під час війни. Новий редактор розділу

Евген Фесенко

#### **АНОТАЦІЯ**

Розвиток рецензованих журналів за профілем щелепно-лицевої хірургії неможливий без керівництва фахівцями кожного з розділів. Одним із таких розділів є розділ присвячений травмі. В умовах широкомасштабної війни на європейському континенті та численних військових конфліктів різної інтенсивності в багатьох куточках земної кулі досвід хірургів у лікуванні бойових, вибухових та вогнепальних травм є одним із найактуальніших напрямків хірургії голови та хірургії шиї. Серед багатьох видів ушкоджень щелепно-лицевої ділянки переломи нижньої щелепи залишаються одним із найчисленніших станів. У цій статті ми представимо вашій увазі новий розділ і його редакторазасновника, а саме професора Коулсарда.

**Ключові слова:** Наскрізні травми, поранення м'яких тканин, вогнепальні поранення, переломи нижньої щелепи, переломи кісток обличчя.

Відповідальний редактор, Київ, Україна.

Кореспонденція: Редакція, «Журнал діагностики та лікування оральної і щелепно-лицевої патології» (ТОВ «ОМФ ПАБЛІШИНГ»). Україна, 02096, м. Київ, вул. Сімферопольська, 13-A, офіс 121. E-mail: i.i.fesenko@dtjournal.org (Євген Фесенко) ORCID: https://orcid.org/0000-0002-8901-1632

Для цитування: Fesenko II. Penetrating trauma and facial fractures: topics that cannot be ignored during wartime, a new section editor. J Diagn Treat Oral Maxillofac Pathol 2023;7(10):115–119.

Стаття отримана 23 жовтня 2023 Прийнята до публікації 27 жовтня 2023 Доступна онлайн 31 жовтня 2023

https://doi.org/10.23999/j.dtomp.2023.10.1

© 2023 ТОВ «ОМФ ПАБЛІШИНГ». Це стаття відкритого доступу під ліцензією СС ВУ (https://creativecommons.org/licenses/by-nc/4.0/).



#### ORIGINAL RESEARCH

# Potentiometric Examination of Patients with Chronic Odontogenic Maxillary Sinusitis in the Presence of Galvanic Pathology

Oleksii O. Tymofieiev<sup>a,\*</sup> & Andrii M. Cherednichenko<sup>b</sup>

#### **ABSTRACT**

**Purpose:** To determine the values of potentiometric parameters in the oral cavity present between metal inclusions, as well as between metal inclusions and the mucous membrane of the alveolar process in patients with chronic odontogenic maxillary sinusitis with galvanic pathology.

**Methods:** 56 patients with chronic odontogenic maxillary sinusitis were divided into two observation groups, which were subjected to potentiometric and general clinical examination methods.

**Results:** In 30 patients with chronic odontogenic maxillary sinusitis with the presence of galvanism (compensated and decompensated forms) in the oral cavity, chronic inflammation in the maxillary sinus occurred without pronounced clinical symptoms, and in 26 patients with oral galvanosis (atypical and typical forms), the clinical symptoms of inflammation in the maxillary sinus were severe with an aggressive course and complications.

**Conclusions:** Based on an examination of 56 patients with chronic odontogenic maxillary sinusitis in the presence of galvanic pathology in the oral cavity, we found that in some types of this pathology, i.e., galvanosis, inflammatory disease in the maxillary sinus is aggressive, with pronounced clinical symptoms, frequent exacerbations of the inflammatory process, the presence of many postoperative inflammatory complications and recurrence of the disease.

**Keywords:** chronic odontogenic maxillary sinusitis, maxillary sinus, galvanic pathology, potentiometry, galvanism, galvanosis, metal inclusions.

Support: no grants received.

**Author Contribution:** The authors confirm their contribution to the paper as follows: study conception, design, and approval of the final version of the manuscript: both authors.

Conflict of Interests: The author has no conflicts of interest to disclose. Study design: Original research.

**Please cite this article as:** Tymofieiev OO, Cherednichenko AM. Potentiometric examination of patients with chronic odontogenic maxillary sinusitis in the presence of galvanic pathology. J Diagn Treat Oral Maxillofac Pathol 2023;7(10):120–131.

Paper received 17 October 2023 Accepted 28 October 2023 Available online 31 October 2023

https://doi.org/10.23999/j.dtomp.2023.10.2

© 2023 OMF Publishing LLC. This is an open access article under the CC BY license (https://creativecommons.org/licenses/by-nc/4.0/).

<sup>&</sup>lt;sup>a</sup> Doctor of Medical Sciences, Professor, Honored Science and Technology Figure of Ukraine, Head of the Maxillofacial Surgery Department, Shupyk National Healthcare University of Ukraine, Kyiv, Ukraine.

<sup>&</sup>lt;sup>b</sup> PhD Researcher, Maxillofacial Surgery Department, Shupyk National Healthcare University of Ukraine, Kyiv, Ukraine.

<sup>\*</sup> Correspondence: Department of Maxillofacial Surgery of Shupyk National Healthcare University of Ukraine based on Kyiv City Clinical Hospital No. 12 Communal Non-profit Enterprise, 4A Profesora Pidvysotskoho Street, Kyiv 01103, Ukraine. E-mail: tymofeev@gmail.com (Oleksii Tymofieiev) ORCID: https://orcid.org/0000-0002-3191-6025

#### **INTRODUCTION**

Replacing defects of individual teeth and tooth rows in prosthetic dentistry, non-precious metal groups and their alloys are widely used. For manufacturing fixed dental prostheses, alloys based on base of base metals are most often used: stainless steel, cobalt-chromium alloy, nickel-chromium, and cobalt chromium molybdenum alloys and others. For the adult population of Ukraine, the need for this type of dental prosthetics is more than 50%. 1-7 Being in the human oral cavity, dissimilar metals in contact with saliva, give positively charged ions in the solution (oral fluid). Consequently, an electric charge appears on the metal denture surrounded by saliva, and a galvanic potential difference occurs between dissimilar metals, i.e. a galvanic element is formed in the oral cavity.

It is known that in the presence of fixed metal inclusions in the mouth different types of pathological effects on the human body are observed: galvanic, toxic-chemical, allergic, etc. As a result of corrosion of metals in the mouth the bridges of dental prostheses lose their basic properties; there appear metal oxides in the oral cavity that adversely affect the mucous membrane and the patient's body. It is proved that all dissimilar metals and alloys cause galvanic currents in the oral cavity. 1,2 And galvanic currents arising in the oral cavity cause the appearance of so-called galvanic pathology, namely galvanism and/or galvanosis. Galvanic pathology leads to the development of local and general complications in the body, which affects the clinical course of many human diseases.1-5

The aim of this study is to determine the values of potentiometric parameters in the oral cavity (potential difference, current strength and electrical conductivity of oral fluid), which exist between metal inclusions, as well as between metal inclusions and the mucosa of the alveolar process in patients with chronic odontogenic maxillary sinusitis<sup>8–13</sup> and to determine the degree of their influence on the severity of the clinical course of the inflammatory process in the maxillary sinus and postoperative outcome.

#### **MATERIAL AND METHODS**

We examined 56 patients with chronic odontogenic maxillary sinusitis who had fixed metal dentures in the oral cavity. All fixed prostheses were

fixed on teeth (without dental implants). The subjects we categorized as having metal inclusions were those with amalgam fillings, metal crowns, cantilever, and bridge dentures. The fixed dentures in these subjects were made of stainless steel, chromium-cobalt, chromium-nickel and other metal alloys, as well as titanium nitride metal protective coating (MPC).

The control group consisted of 27 practically healthy people (without comorbidities) of the same age, but without metal inclusions in the oral cavity (amalgam fillings and metal fixed dentures) with obligatory sanitized oral cavity.

Depending on the galvanic pathology detected in the patient's oral cavity, all 56 subjects with chronic odontogenic maxillary sinusitis were divided into two observational groups. The first group consisted of 30 patients with galvanic pathology in the oral cavity in the form of galvanism (compensated and decompensated form).

The compensated form of galvanism was diagnosed in 4 out of 30 patients, i.e. in 13.3% of the subjects, and the decompensated form – in 26 patients (86.7%). The second group consisted of 26 patients with chronic odontogenic maxillary sinusitis in whom galvanosis (atypical and typical forms) was detected in the oral cavity. Atypical form of galvanosis has a synonym: hidden form. Galvanosis in the second observation group occurred in the atypical form in 14 patients (53.8%) and in the typical form in 12 subjects (46.2%).

All patients underwent general clinical examination, which included examination, palpation, percussion of teeth, radiography, general blood analysis and other methods. To determine the pH of oral fluid we used a standard pH-meter. For the potentiometric method of examination, we used an automatic digital potentiometer (Pitterling μg-potential, Electronic GmbH München, Germany). The device automatically determines the potential difference in the range from 0 to 999 mV, current strength in the range from 0 to 99 μA and electrical conductivity of oral fluid in the oral cavity in microsiemens (µSm). All potentiometric parameters were measured in the following areas (points) of the oral cavity: between metal inclusions (M-M), as well as between metal inclusions and the mucous membrane of the alveolar processes of the jaws.

Potentiometric indices in each subject were measured twice (during their hospitalization and after surgical intervention). Repeated measurement of potentiometric indices was justified by the fact that when galvanic pathology was detected in a patient with chronic maxillary sinusitis, it was necessary to remove metal inclusions that were the cause of the development of this pathology.

All numerical data obtained during the survey were processed by mathematical method with calculation of Student's criterion. The indicators were considered reliable at p < 0.05.

#### RESULTS AND DISCUSSION

We analyzed clinical and potentiometric data in the subjects of the first observation group – 30 patients with chronic odontogenic maxillary sinusitis with the presence of galvanism (compensated and decompensated forms) in the oral cavity. In the subjects of this study group the number of metal inclusions in the oral cavity ranged from 3 to 10 orthopedic units.

Let us analyze the clinical symptoms of chronic odontogenic maxillary sinusitis<sup>8-13</sup> in the subjects of the first observation group. The patients had the following complaints: unilateral headaches were detected in 12 patients (in 40.0% of cases), nasal congestion on the side of maxillary sinusitis – in 18 patients (in 60.0%), nasal breathing disorders - in 18 patients (in 60.0%), decreased sense of smell in 22 patients (in 73.3%), decreased sense of smell - in 22 people (73.3%), in the history of periodic (2 or more times) appearance of facial swelling, i.e. presence of exacerbations of chronic inflammatory process in the maxillary sinus – in 1 person (3.3%). When patients were hospitalized, swelling in the suborbital and cheek areas was present in 4 people (13.3%), and discharge of stinky mucus from the corresponding half of the nose - in 21 people (70.0%).

During visual examination of the patients, 8 patients (26.7% of cases) had facial asymmetry in the suborbital and cheek areas on the affected side. Skin hyperemia was absent in all subjects, the skin was collected in a fold and opening of the mouth was not difficult. Of the 30 subjects, the causative teeth had been extracted in 10 (33.3%) before their hospitalization. In 9 out of 10 (90.0%) of them, an oro-antral communication with the maxillary sinus appeared after the extraction of the causative teeth, and 1 (10.0%) had an oro-antral (primary) fistula (this patient applied for hospitalization three weeks after the extraction of the causative tooth). In the

area of the cavities of previously extracted causative teeth in 10 people (33.3%), the mucosa was gaping and there was a communication with the maxillary sinus, from which purulent contents were released. The mucous membrane of the alveolar process on the maxillary side was edematous and hyperemic in all patients (100%).

On radiographs and computed tomography scans of the nasal cavities in this group of patients there was darkening of the maxillary sinuses in all subjects, which was limited in nature with predominant lesion of its inferior and external walls. The predominant lesion of the lower and external walls is explained by the localization of odontogenic focus of infection – the source of chronic maxillary sinusitis.

Out of 30 patients with chronic odontogenic maxillary sinusitis the foci of infection, which in this group were the etiologic factor of inflammation development in the chronic inflammation in the maxillary sinus, were as follows: chronic granulomatous periodontitis in 7 patients (23.3%), chronic granulomatous periodontitis in 18 patients (60.0%), radicular cysts in 5 patients (16.7%).

Now let us examine the condition of fixed metal dentures in the first, previously mentioned observation group. Fixed metal dentures were made of stainless steel (in 7 patients, i.e. 23.3% of cases), chromium-cobalt (chromium-nickel) alloy – in 12 patients (40.0%), the presence of MPC of titanium nitride – in 11 patients (36.7%). Metal fixed dental prostheses in patients with galvanism were fabricated in different terms and the duration of their fixation on the teeth was from 5 months to 1.5 years.

During visual inspection of the surface of metal structures of dental prostheses, we found fractures in soldering points in 2 people (6.7%), fractures or breaks in ceramic or plastic parts of dental prostheses in 7 people (23.3%), uneven distribution (pathological erasability) of titanium nitride MPC on the surface of metal structures of dental prostheses ("bald areas") in 7 people (23.3%).

Analysis of laboratory examination of patients. During the examination of oral fluid pH in the patients of the first observation group this index was  $6.7\pm0.2$  units (with fluctuations from 6.2 to 7.8). In the control group (22 practically healthy people) the oral fluid pH values amounted to  $7.2\pm0.2$  units (with fluctuations from 6.1 to 8.2). Comparing the pH changes in the subjects of the first group with

healthy people, it should be noted that in this group of observation we did not find significant changes in pH (p > 0.05) compared to the norm.

Potentiometric indices of healthy people (without the presence of metal inclusions in the oral cavity) were as follows: potential difference –  $32.6\pm2.9$  mV; current strength –  $2.9\pm0.2$   $\mu$ A; electrical conductivity of oral fluid –  $2.7\pm0.2$   $\mu$ Sm.

Indices of potentiometric (galvanic) measurements in the subjects of the first observation group are presented in Figures 1–3. Analyzing the obtained potentiometric indices between metal inclusions (M-M) during hospitalization of patients we found the following values: potential difference was 71.5±5.5 mV; current strength – 7.6±0.8  $\mu$ A; electrical conductivity of oral fluid – 9.9±1.2  $\mu$ Sm. The analysis of potentiometric indices between metal and alveolar mucosa during hospitalization was as follows: potential difference – 65.3±4.4

mV; current strength - 6.5±0.6 μA; electrical conductivity of oral fluid - 8.5±0.9 µSm. All these indices were significantly higher than normal (p < 0.001) compared to healthy subjects. After the operation (sparing maxillary sinus surgery with local plasty of oro-antral communication) potentiometric parameters between metals (M-M) changed unreliably (p > 0.05) and amounted to: potential difference – 77.9±6.7 mV; current strength – 8.8±1.0 μA; electrical conductivity of oral fluid – 10.5±1.3 μSm. Potentiometric parameters between the metal and the mucous membrane of the alveolar outgrowth (M-SOAO) after the operation also changed unreliably ( $p_1 > 0.05$ ): potential difference was 53.8 $\pm$ 2.8 mV; current strength – 5.7 $\pm$ 0.5  $\mu$ A; electrical conductivity of the oral fluid - 7.7±0.8 μSm. Thus, all previously listed potentiometric parameters before and after the performed operation did not differ significantly ( $p_1 > 0.05$ ).

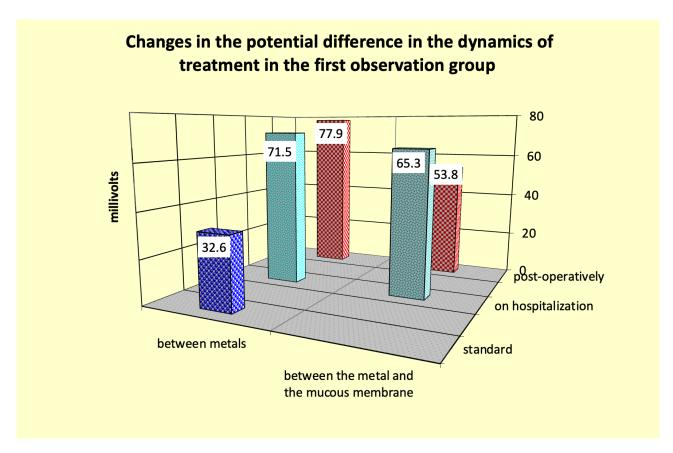

**FIGURE 1.** Changes in the potential difference in the dynamics of treatment in the first observation.

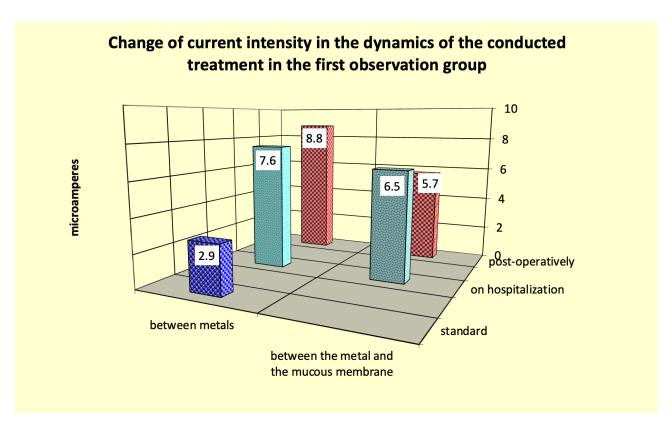

**FIGURE 2.** Change of current intensity in the dynamics of the conducted treatment in the first observation group.

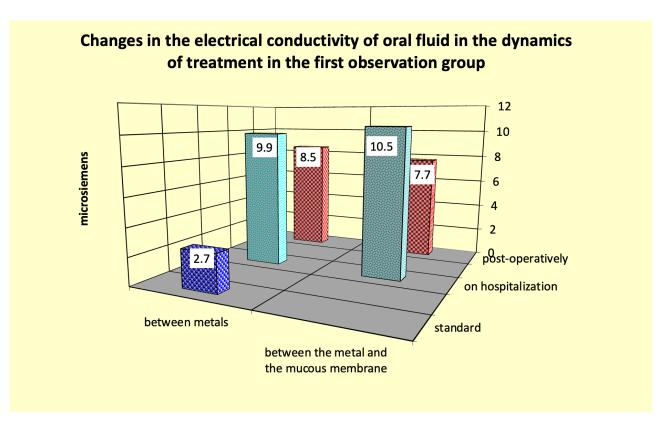

**FIGURE 3.** Changes in the electrical conductivity of oral fluid in the dynamics of treatment in the first observation group.

According to the obtained potentiometry data, it should be noted that in patients with chronic odontogenic maxillary sinusitis, in whom galvanism (compensated and decompensated forms) was detected in the oral cavity, i.e. in the subjects of the I observation group, the clinical symptomatology of inflammation in the maxillary sinus (chronic maxillary sinusitis) was not pronounced and without aggressive course. During the first 3-4 days after the operation in 7 out of 30 patients of this group (23.3%) the postoperative period passed with high temperature (from 37.7 to 39.0°C). Clinically, postoperative edema of soft tissues (infraorbital, cheek, zygomatic areas, and upper lip) of the middle zone of the face in these terms was low expressed, which was accompanied by its insignificant asymmetry. Skin hyperemia was absent in all operated patients. In 16 out of 30 patients (53.3%) after the operation, within 5-6 days, there was pain of medium severity in the area of the maxillary bone, as well as in the area of the postoperative wound along the transitional fold and the alveolar process, as well as there was a slight discharge of blood from the corresponding half of the nose. The general condition of all patients in this group in the postoperative period was satisfactory. Three patients (10.0%) had weakness, 2 patients (6.7%) - malaise, and 3 patients (10.0%) - dizziness.

During 3-4 days after the operation, the mucosa in the area of the postoperative wound (along the transitional fold and alveolar process) was moderately edematous and slightly hyperemic in all subjects; during this period, mucosal infiltration was poorly expressed and superficial. On the 6th-7th day after the operation the hyperemia of the edges of postoperative wounds was absent and there was no infiltration of its walls. Only in 4 patients (13.3% of cases) on the 2nd-4th day after the operation the walls of the postoperative wound were slightly covered with fibrin plaque, but on the 5th-6th day the fibrin plaque on the wound walls was absent in all the patients. The sutures after the operation were fixed in all patients.

As a result, summarizing the previously conducted examination of patients with chronic odontogenic maxillary sinusitis with the presence of galvanism in the oral cavity (compensated and decompensated forms), i.e. the subjects of the first observation group, chronic inflammation in the maxillary sinus

proceeded without pronounced clinical symptoms. The exacerbation of the inflammatory process was rare – in 1 subject (3.3%). Among the inflammatory complications in the postoperative period, we found only gingivitis in the oral cavity in 19 people (63.3%), which was located in the area of existing fixed metal dentures, which in our opinion is the result of galvanic pathology - galvanism in the oral cavity of these subjects. We did not observe any other inflammatory complications in the area of perimandibular soft tissues of postoperative wounds and recurrences of inflammatory disease of the maxillary sinus in this observation group.

We analyzed clinical and potentiometric data in the subjects of the second observation group – 26 patients with chronic odontogenic maxillary sinusitis with the presence of galvanosis (atypical and typical forms) in their oral cavity. The number of metal inclusions in the oral cavity of these patients, as we have previously indicated, ranged from 3 to 19 orthopedic units.

Let us analyze the clinical symptomatology of chronic odontogenic maxillary sinusitis in the subjects of the second observation group. The patients had the following complaints: intense unilateral headaches were detected in 26 patients (in 100% of cases), nasal congestion on the side of maxillary sinusitis was in 24 patients (92.3%), nasal breathing disorder - in 25 patients (96.2%), decreased sense of smell - in 25 patients (96.2%), and the history of periodic exacerbation of inflammatory process in maxillary sinus (2 and more times) was noted in 17 patients (65.4%). When interviewing the patients, complaints about swelling in the infraorbital and cheek areas were present in 12 patients (46.2%), discharge of stinky mucus from the corresponding half of the nose – in 25 patients (96.2%).

When examining the patients objectively, 7 patients (26.9% of cases) had facial asymmetry in the infraorbital region on the side of maxillary sinusitis. Skin hyperemia was absent in all subjects, the skin was collected in a fold. Opening of the mouth was not difficult in all patients. Out of 26 subjects of the second observation group, the causative teeth were extracted in 8 patients (30.8%) before hospitalization. In the area of the cavities of the previously extracted teeth the mucous membrane was gaping, an oroantral communication with the maxillary sinus was detected, from which malodorous purulent contents

were discharged. The mucous membrane of the alveolar process on the side of chronic maxillary sinus was edematous and hyperemic in all patients.

Twenty-six subjects with galvanosis had fixed metal dentures, which were made of base metals and their alloys, in 23 patients (88.5%), and 3 subjects (11.5%) had both metal-ceramic and base metal and their alloy dentures in the oral cavity at the same time. In the second observation group of patients, metal dentures were made of stainless steel (in 3 patients, i.e. in 11.5% of cases), chromium-cobalt (chromium-nickel) alloy – in 10 patients (38.5%), MPC of titanium nitride – in 13 patients (50.0%). Metal fixed dental prostheses in patients with galvanosis were fabricated at different dates and the duration of their fixation on the teeth was from 1 to 5 years.

Complaints from the general condition of the organism were revealed. When interviewing 26 patients, we found that almost all patients (100%) complained of rapid fatigability (weakness), poor sleep – 22 patients (84.6%), frequent bilateral headaches - 3 patients (11.5%), nausea – in 7 patients (26.9%). Diseases of respiratory organs (chronic bronchitis) in patients of this group we found out in 7 people (26.9%), skin diseases (eczema, dermatitis) – in 2 people (7.7%), gastrointestinal pathology (chronic gastritis, chronic cholecystitis, and pancreatitis) – in 12 people (46.2%). Allergic reactions to medications and food products were not found in the second observation group.

Then complaints from galvanic pathology (galvanosis) were identified. A metallic and/or sour taste in the mouth was noted in 11 out of 26 subjects (42.3%), "passing current" at the contact with a metal spoon while eating – in 4 people (15.4%), paresthesia of the tongue and inner surface of the lips (upper and/ or lower) - in 8 people (30.8%), a feeling of bitterness - in 3 people (11.5%), burning of the mucous membrane at the place of contact with the metal part of the dental prosthesis – in 10 people (38.5%). Swelling, redness of the mucous membrane and petechial hemorrhages in the place of contact with metal parts of the denture were observed in 3 people (11.5%). Disturbance of taste sensitivity was observed in 5 patients (19.2%) and salivation (dry mouth) in 6 patients (23.1%). In addition to local symptoms of galvanosis, 4 out of 26 examined patients (15.4%) were diagnosed with general changes in the organism by family physicians (internist) and diagnosed with

increased fatigue syndrome (decreased efficiency, apathy, daytime sleepiness, anxiety, etc.) and chronic fatigue syndrome (significant decrease in physical and mental efficiency).

Visual inspection of the surface of metal structures in 26 patients with chronic odontogenic maxillary sinusitis of the second observation group revealed fractures in the soldering points of fixed dentures in 8 patients (30.8%), breaks or fractures of ceramic or plastic parts of dentures – in 3 patients (11.5%), dark oxide film at the solder location – in 7 patients (26.9%), areas of corrosive lesions – in 5 patients (19.2%), uneven distribution (pathologic abrasion) of titanium nitride metal protective coating on the surface of the metal structure of the denture ("bald areas") – in 12 patients (46.2%). Thirteen out of 26 patients (50.0%) had a combination of detected defects (dark oxide film and fractures of the ceramic parts of the dentures, etc.).

Out of 26 patients with chronic odontogenic maxillary sinusitis, the focus of infection that were the etiologic factor of inflammation development in the maxillary sinus were as follows: granulomatous periodontitis in 8 patients (30.8%), peri-apical granuloma in 14 patients (53.8%), and radicular cysts in 4 patients (15.4%).

Radiographs and computed tomograms of the nasal cavities showed darkening of the maxillary sinuses in all subjects of a diffuse nature with predominant involvement of its lower and outer walls. In 17 patients (65.4%) of the second group the inner wall of the maxillary sinus was involved in inflammation.

Examination of oral fluid pH in 26 patients of the second group (with galvanosis) showed that this index was  $6.2\pm0.2$  units (with fluctuations from 5.3 to 7.6). In the control group of observation (22 practically healthy people), the oral fluid pH values were  $7.2\pm0.2$  units (with fluctuations from 6.1 to 8.2). Comparing changes in pH of oral fluid in patients with galvanosis with healthy people, it should be noted that in subjects with galvanosis we did not find a significant decrease in its pH (p > 0.05) compared to the norm.

It should be noted that we could not find significant changes in the oral fluid pH values of the subjects between the first and second observation groups (p > 0.05). The greatest deviations – decrease in pH of oral fluid were found in the subjects with

the maximum number (more than 10 prosthetic units) of fixed metal dentures in the oral cavity.

Indices potentiometric (galvanic) measurements in the subjects of the second observation group are presented in Figures 4-6. Analyzing the obtained potentiometric indices between metal (M-M) we found the following: potential difference - 175.9±27.5 mV; current strength - 17.5±2.9 µA; electrical conductivity of oral fluid - 18.4±3.0 µSm. Potentiometric indices between metal and mucous membrane of alveolar process at hospitalization were as follows: potential difference - 153.8±23.0 mV; current strength -14.8±2.3 µA; electrical conductivity of oral fluid -15.9±0.9 μSm. When the patients were hospitalized, all the above parameters were significantly higher than normal (p < 0.001). After the performed operation (sparing maxillary sinus surgery with local plasty of oro-antral communication) potentiometric indices between metals (M-M) changed unreliably (p > 0.05) and amounted to: potential difference – 180.9±28.3 mV; current strength - 18.3±3.0 μA; electrical conductivity of oral fluid - 19.0±3.2 uSm. Potentiometric indices before and after the operation were not significantly different from each other (p > 0.05). The indices between the metal and the mucous membrane of the alveolar process after the performed operation also did not significantly  $(p_1 > 0.05)$  change in comparison with the previous examination (hospitalization): potential difference - 142.9±20.8 mV; current strength - 14.0±2.2 μA; electrical conductivity of the oral fluid - 16.7±2.7 μSm. All previously studied potentiometric indices did not differ significantly  $(p_1 > 0.05)$  from the previous measurement period, i.e. the time of hospitalization.

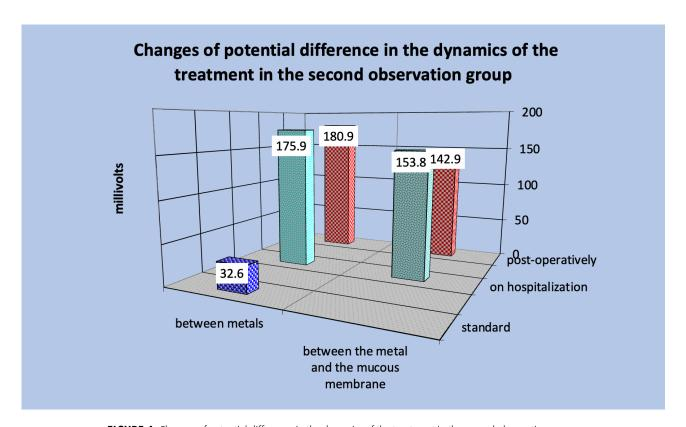

**FIGURE 4.** Changes of potential difference in the dynamics of the treatment in the second observation group.

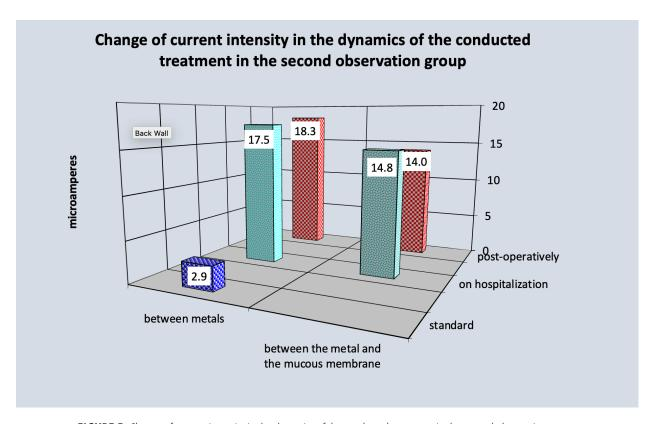

**FIGURE 5.** Change of current intensity in the dynamics of the conducted treatment in the second observation group.

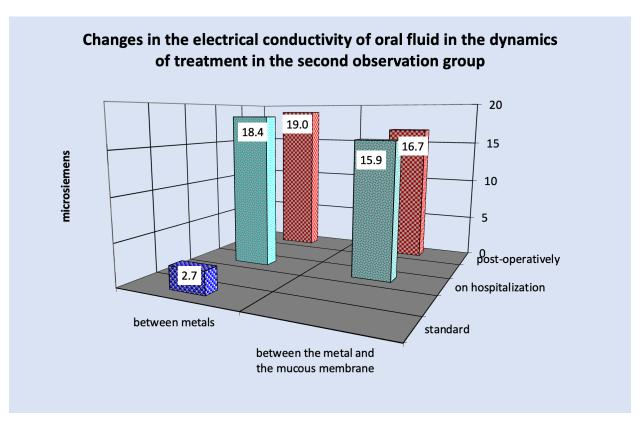

**FIGURE 6.** Changes in the electrical conductivity of oral fluid in the dynamics of treatment in the second observation group.

It should be noted that in patients with chronic odontogenic maxillary sinusitis in whom galvanosis (atypical and typical forms) was detected in the oral cavity, the clinical symptomatology of inflammation of the maxillary sinus was pronounced with an aggressive course. During the first 3-4 days after the operation in 23 out of 26 patients (88.5%) the postoperative period passed with high temperature (from 37.7 to 39.0°C). In 24 subjects (in 92.3% of cases) the edema of soft tissues (infraorbirtal, cheek, zygomatic regions, and upper lip) of the middle zone of the face was pronounced, which was accompanied by its significant asymmetry. In 13 out of 24 previously mentioned patients, i.e. in 54.2% of the examined patients, there was skin hyperemia during the first 3-4 days after the operation. All patients (in 100% of cases) had severe postoperative pain in the area of the maxillary bone, as well as in the area of the wound along the transitional fold and the alveolar process, as well as significant bloody discharge with blood streaks from the corresponding half of the nose for 5-6 days after the operation. The general condition in all patients of this group in the postoperative period was significantly disturbed. Within 6-7 days after the operation 22 patients (84.6%) had marked weakness, 20 patients (76.9%) - malaise, 15 patients (57.7%) dizziness.

In all subjects, the wound edges of the postoperative wound on the mucosal side (along the transitional fold and alveolar process) were infiltrated, edematous and brightly hyperemic during the first 3-4 days after surgery. During this period, inflammatory infiltration of the mucosa of the postoperative wound was pronounced and deep. On 6-7 days after the operation the edges of postoperative mucosal wounds were already moderately hyperemic and superficially infiltrated. Postoperative wounds on the 2nd-4th day after the operation in 13 patients (50.0%) the walls were covered with a pronounced fibrin plaque, and on the 5th-6th day the fibrin plaque on the wound walls was found in single cases. Postoperative sutures were fixed.

In patients with chronic odontogenic maxillary sinusitis with the presence of galvanosis (atypical and typical forms) in the oral cavity, gingivitis was detected in almost all patients (in 100% of cases). Gingivitis was in the area of fixed metal dental prostheses. The most pronounced postoperative

inflammatory phenomena in the oral cavity were in the subjects who had stamped-soldered metal structures in the oral cavity, as well as in patients with chromocobalt (chromium-nickel) metal inclusions, as well as in those with defects in the metal protective coating of titanium nitride (in areas of damage and abrasion of titanium nitride of prostheses).

In all operated patients of the second observation group in the postoperative period such a complication as the presence of inflammatory infiltrate of peri-mandibular soft tissues and oral mucosa in the area of the operation was detected. In all cases after the operation, we prescribed antibacterial treatment. At repeated visits of these patients to the clinic (in 10-15 days) inflammatory infiltration of peri-mandibular soft tissues significantly decreased, but facial asymmetry remained in 12 subjects (in 46.2%), which was also observed on the side of mucous membranes in the area of the postoperative wound. In 3-4 weeks after the operation 9 patients (34.6%) of this group developed osteomyelitic process of the maxillary bone, i.e. recurrence of odontogenic inflammation of the maxillary sinus was diagnosed.

#### **CONCLUSIONS**

Based on the examination of patients with chronic odontogenic maxillary sinusitis in the presence of galvanic pathology in the oral cavity, we found that in some types of this pathology, i.e. galvanosis, the inflammatory disease in the maxillary sinus runs aggressively, with pronounced clinical symptoms, frequent exacerbations of the inflammatory process, the presence of many postoperative inflammatory complications and recurrences of the disease.

#### **REFERENCES (13)**

- Tymofieiev OO. Maxillofacial surgery (Russian).
   3rd ed. Kyiv: Medicine, All-Ukrainian Specialized Publishing House; 2020.
- 2. Tymofieiev OO. Manual of maxillofacial and dental surgery (Russian). 5th ed. Kyiv: Chervona Ruta-Turs; **2012**:319–32.
- 3. Tymofieiev OO. Maxillofacial surgery and surgical dentistry (Russian). Volume 1. Kyiv: Medicine, All-Ukrainian Specialized Publishing House; **2020**.
- 4. Tymofieiev OO. Maxillofacial surgery and surgical dentistry (Russian). Volume 2. Kyiv: Medicine, All-

- Ukrainian Specialized Publishing House; 2022.
- 5. Tymofieiev OO, Pavlenko OO, Tymofieiev OO. Galvanic pathology in stomatology (Ukrainian). Kyiv: TOV Stal publishing house LLC; **2014**.
- 6. Tymofieiev OO, Tymofieiev OO, Ushko NO, Yarifa MO. Question of the etiology of malignant neoplasms. *J Diagn Treat Oral Maxillofac Pathol* **2017**;1(3–4):175–82.
  - https://doi.org/10.23999/j.dtomp.2017.3-4.11
- 7. Tymofieiev OO, Ushko NO, Tymofieiev OO, et al. Clinical classification of galvanic manifestations, emerging in the oral cavity after the installation of metal inclusions (lecture) (Russian). *Modern Dent* **2019**;95(1):74–9.
  - https://doi.org/10.33295/1992-576X-2019-1-74-79
- 8. Yun Y, Yagi M, Sakagami T, et al. Odontogenic maxillary sinusitis: therapeutic management of cases with oroantral fistulae. *Sinusitis* **2021**; 5(1):53–8. https://doi.org/10.3390/sinusitis5010006

- 9. Psillas G, Papaioannou D, Petsali S, et al. Odontogenic maxillary sinusitis: a comprehensive review. *J Dent Sci* **2021**;16(1):474–81. https://doi.org/10.1016%2Fj.jds.2020.08.001
- Raj G, Raj M, Pheng Loh JS. Pathophysiology and clinical presentation of odontogenic maxillary sinusitis. *Dent Rev* 2022;2(2):100044. https://doi.org/10.1016/j.dentre.2022.100044
- 11. Pokorny A, Tataryn R. Clinical and radiologic findings in a case series of maxillary sinusitis of dental origin. *Int Forum Allergy Rhinol* **2013**;3(12):973–9. https://doi.org/10.1002/alr.21212
- 12. Bomeli SR, Branstetter BF 4th, Ferguson BJ. Frequency of a dental source for acute maxillary sinusitis. *Laryngoscope* **2009**;119(3):580–4. https://doi.org/10.1002/lary.20095
- 13. Whyte A, Boeddinghaus R. Imaging of odontogenic sinusitis. *Clin Radiol* **2019**;74(7):503–16. https://doi.org/10.1016/j.crad.2019.02.012



#### ОРИГІНАЛЬНЕ ДОСЛІДЖЕННЯ

UKRAINIAN LANGUAGE

# Потенціометричне обстеження хворих із хронічним одонтогенним верхньощелепним синуситом за наявності гальванічної патології

Олексій Тимофєєв<sup>а,\*</sup> та Андрій Чередніченко<sup>ь</sup>

#### **АНОТАЦІЯ**

**Мета.** Метою дослідження було визначення величини потенціометричних показників у порожнині рота, що наявні між металевими включеннями, а також між металевими включеннями та слизовою оболонкою альвеолярного відростка у хворих на хронічний одонтогенний верхньощелепний синусит (гайморит) з гальванічною патологією.

**Методи.** 56 обстежених із хронічним одонтогенним верхньощелепним синуситом було розділено на дві обстежувані групи спостереження, яким проводилися потенціометричні та загальноклінічні обстеження.

**Результати.** У 30 хворих на хронічний одонтогенний верхньощелепний синусит із наявністю у них у порожнині рота гальванізму (компенсованої та декомпенсованої форм) хронічне запалення у верхньощелепній пазусі протікало без яскраво вираженої клінічної симптоматики, а у 26 хворих, у яких у порожнині рота виявлено гальваноз (атипової та типової форми), клінічна симптоматика прояву запалення у верхньощелепній пазусі була вираженою з агресивним перебігом та при наявності ускладнень.

**Висновки.** На підставі проведеного обстеження 56 хворих на хронічний одонтогенний верхньощелепний синусит за наявності в порожнині рота гальванічної патології нами встановлено, що при деяких видах цієї патології, тобто при гальванозі, запальне захворювання у верхньощелепній пазусі протікає агресивно, з яскраво вираженою клінічною симптоматикою, частими загостреннями запального процесу, наявністю великої кількості післяопераційних запальних ускладнень і рецидивами захворювання.

**Ключові слова:** хронічний одонтогенний верхньощелепний синусит, гайморит, верхньощелепна пазуха, гальванічна патологія, потенціометрія, гальванізм, гальваноз, металеві включення.

Підтримка. Гранти не отримано.

Внесок автора. Автори підтверджують свій внесок у статтю наступним чином: створення концепції дослідження, формуванню дизайну і затвердження остаточної версії рукопису — Олексій Тимофєєв та Андрій Чередніченко.

**Конфлікт інтересів.** Автори не мають конфлікту інтересів, про який слід розкоивати.

Дизайн дослідження: оригінальне дослідження.

Для цитування: Tymofieiev OO, Cherednichenko AM. Potentiometric examination of patients with chronic odontogenic maxillary sinusitis in the presence of galvanic pathology. J Diagn Treat Oral Maxillofac Pathol 2023;7(10):120–131.

Манускрипт отриманий 17 жовтня 2023 Прийнятий до публікації 28 жовтня 2023 Стаття доступна онлайн 31 жовтня 2023

https://doi.org/10.23999/j.dtomp.2023.10.2

© 2023 ТОВ «ОМФ ПАБЛІШИНГ». Це стаття відкритого доступу під ліцензією СС ВУ (https://creativecommons.org/licenses/by-nc/4.0/).

<sup>&</sup>lt;sup>а</sup> Тимофєєв Олексій Олександрович – д. мед. н., професор, заслужений діяч науки і техніки України, завідувач кафедри щелепно-лицевої хірургії Національного університету охорони здоров'я України імені П. Л. Шупика.

<sup>&</sup>lt;sup>b</sup> Чередніченко Андрій Миколайович – аспірант кафедри щелепнолицевої хірургії Національного університету охорони здоров'я України імені П. Л. Шупика.

<sup>\*</sup> Кореспонденція: Department of Maxillofacial Surgery of Shupyk National Healthcare University of Ukraine based on Kyiv City Clinical Hospital No. 12 Communal Non-profit Enterprise, 4A Profesora Pidvysotskoho Street, Kyiv 01103, Ukraine. E-mail: tymofeev@gmail.com (Oleksii Tymofieiev) ORCID: https://orcid.org/0000-0002-3191-6025





№ R3M 804 252 B2



Сертифікат відповідності технічного регламенту щодо медичних виробів

Switzerland Aarbergerstrasse 107A, CH-2502 Biel, Phone/Fax +41 323230188 info@u-impl.com www.u-impl.com